



Hepatic Venous Occlusive Disease with Immunodeficiency

Synonym: VODI

Tony Roscioli, MBBS, FRACP, PhD,¹ John B Ziegler, MBBS, FRACP, MD,² Michael Buckley, MBChB, PhD, FRCPA, FHGSA,³ and Melanie Wong, MBBS, FRACP, FRCPA, PhD⁴

Created: February 21, 2007; Updated: January 12, 2017.

Summary

Clinical characteristics

Hepatic venous occlusive disease with immunodeficiency (VODI) is characterized by: (1) primary immunodeficiency; and (2) terminal hepatic lobular vascular occlusion and hepatic fibrosis manifest as hepatomegaly and/or hepatic failure. Onset is usually before age six months. The immunodeficiency comprises severe hypogammaglobulinemia, clinical evidence of T-cell immunodeficiency with normal numbers of circulating T cells, absent lymph node germinal centers, and absent tissue plasma cells. Bacterial and opportunistic infections including *Pneumocystis jirovecii* infection, mucocutaneous candidiasis, and enteroviral or cytomegalovirus infections occur. In the past the prognosis for affected individuals was poor, with 100% mortality in the first year of life if unrecognized and untreated with intravenous immunoglobulin (IVIG) and *Pneumocystis jirovecii* prophylaxis. However, with early recognition and treatment there is a marked improvement in prognosis.

Diagnosis/testing

The diagnosis of VODI is established in a proband with the following clinical diagnostic criteria:

- Clinical evidence of primary immunodeficiency
- Hepatomegaly or evidence of hepatic failure in a proband or a first-degree relative
- Onset usually before age six months
- Family history consistent with autosomal recessive inheritance

Author Affiliations: 1 Clinical Geneticist, School of Women's and Children's Health University of New South Wales Sydney Children's Hospital Sydney, Australia; Email: t.roscioli@garvan.org.au. 2 Clinical Immunologist, Sydney Children's Hospital Sydney, Australia; Email: j.ziegler@unsw.edu.au. 3 Director, SEALS Molecular and Cytogenetics Laboratory Prince of Wales Hospital Sydney, Australia; Email: michael.buckley@health.nsw.gov.au. 4 Clinical Immunologist and Immunopathologist, Children's Hospital Westmead Sydney, Australia; Email: melanie.wong@health.nsw.gov.au.

Identification of biallelic pathogenic variants in *SP110* on molecular genetic testing establishes the diagnosis if clinical features are inconclusive.

Management

Treatment of manifestations: IVIG and *Pneumocystis jirovecii* prophylaxis as soon as the diagnosis of VODI is established; appropriate, prompt treatment of infections; consider hepatic transplantation, although rate of complications may be high; bone marrow transplantation may be efficacious with appropriate conditioning therapy.

Prevention of primary manifestations: IVIG and *Pneumocystis jirovecii* prophylaxis.

Surveillance: Regular monitoring of hepatic function, platelet count, and hemoglobin level; routine monitoring of serum and urine electrolytes as the syndrome of inappropriate anti-diuretic hormone (SIADH) may occur; measurement of immunoglobulin concentrations prior to IVIG infusions; broncho-alveolar lavage to diagnose *Pneumocystis jirovecii* infection; viral cultures or lung function studies as needed; cerebrospinal imaging to diagnose leukodystrophy when clinically indicated.

Agents/circumstances to avoid: Agents known to predispose to hepatic veno-occlusive disease (hVOD) including cyclophosphamide and senecio alkaloids/bush teas.

Evaluation of relatives at risk: If both pathogenic variants in the family are known, molecular genetic testing of sibs of a proband who are younger than age 12 months to allow for early diagnosis and treatment.

Genetic counseling

VODI is inherited in an autosomal recessive manner. The parents of an affected child are obligate heterozygotes (carriers) and therefore carry one pathogenic variant. Heterozygotes are asymptomatic. At conception, each sib of an affected individual has a 25% chance of being affected, a 50% chance of being an asymptomatic carrier, and a 25% chance of being unaffected and not a carrier. Carrier testing for at-risk relatives and prenatal testing for pregnancies at increased risk are possible if both pathogenic variants in a family are known.

Diagnosis

Suggestive Findings

Hepatic veno-occlusive disease with immunodeficiency (VODI) **should be suspected** in individuals with the following.

Clinical diagnostic criteria

- Clinical evidence of immunodeficiency with bacterial and opportunistic infections including *Pneumocystis jirovecii* infection, mucocutaneous candidiasis, and enteroviral or cytomegalovirus infections
- Hepatomegaly or evidence of hepatic failure, not explained by other factors, in the affected individual or a first degree relative (hepatic veno-occlusive disease is usually present and pathognomonic but may not be found, or may have resolved)
- Onset usually before age six months
- Family history consistent with autosomal recessive inheritance

Laboratory features

- Low serum concentrations of IgA, IgM, and IgG

Note: Immunoglobulin levels are age specific and laboratory specific and thus should be compared against appropriate local reference ranges.

- Normal lymphocyte numbers and CD4 and CD8 percentages
- Normal lymphocyte proliferative responses to mitogens
- Low intracellular cytokine production

Radiographic features

- Hepatic ultrasonography. Features consistent with hepatic veno-occlusive disease (hVOD) may include hepatosplenomegaly, gallbladder wall thickening, increased portal vein diameter, reduced hepatic vein diameter, ascites, and re-canalization of the *ligamentum teres*.
- Doppler ultrasound examination. Features consistent with hVOD may include reduced portal venous flow, flow in the para-umbilical vein, and increased resistance in the hepatic artery.

Histopathologic features

- hVOD (also known as sinusoidal obstruction syndrome) may include fibrous concentric narrowing of zone 3 terminal hepatic venules, centrilobular hepatocyte necrosis, and sinusoidal congestion (see Figure 1).
- Note: If hepatic biopsy is contraindicated, hepatic ultrasonography and Doppler ultrasonography may provide supportive evidence of hVOD.

Establishing the Diagnosis

The diagnosis of VODI is **established** in a proband with the above clinical diagnostic criteria. Identification of biallelic pathogenic variants in *SP110* on molecular genetic testing establishes the diagnosis if clinical features are inconclusive (see Table 1).

Molecular testing approaches can include **single-gene testing**, use of a **multigene panel**, and **more comprehensive genomic testing**.

- **Single-gene testing.** Sequence analysis of *SP110* is performed first and followed by gene-targeted deletion/duplication analysis if only one or no pathogenic variant is found.

Targeted analysis for the c.642delC pathogenic variants can be performed first in individuals of Lebanese ancestry.

Sequence analysis of *SP110* may be performed in a tiered approach beginning with exons 2, 4, 5 and 8 (reference sequence: LRG_109). Sequencing of the entire coding region of 19 exons and an alternatively spliced exon 15 in the Sp110c isoform is performed if neither or only one pathogenic variant is identified in exons 2, 4, 5 and 8.

- **A multigene panel** that includes *SP110* and other genes of interest (see Differential Diagnosis) may also be considered. Note: (1) The genes included in the panel and the diagnostic sensitivity of the testing used for each gene vary by laboratory and are likely to change over time. (2) Some multigene panels may include genes not associated with the condition discussed in this *GeneReview*; thus, clinicians need to determine which multigene panel is most likely to identify the genetic cause of the condition while limiting identification of variants of uncertain significance and pathogenic variants in genes that do not explain the underlying phenotype. (3) In some laboratories, panel options may include a custom laboratory-designed panel and/or custom phenotype-focused exome analysis that includes genes specified by the clinician. (4) Methods used in a panel may include sequence analysis, deletion/duplication analysis, and/or other non-sequencing-based tests.

For an introduction to multigene panels click [here](#). More detailed information for clinicians ordering genetic tests can be found [here](#).

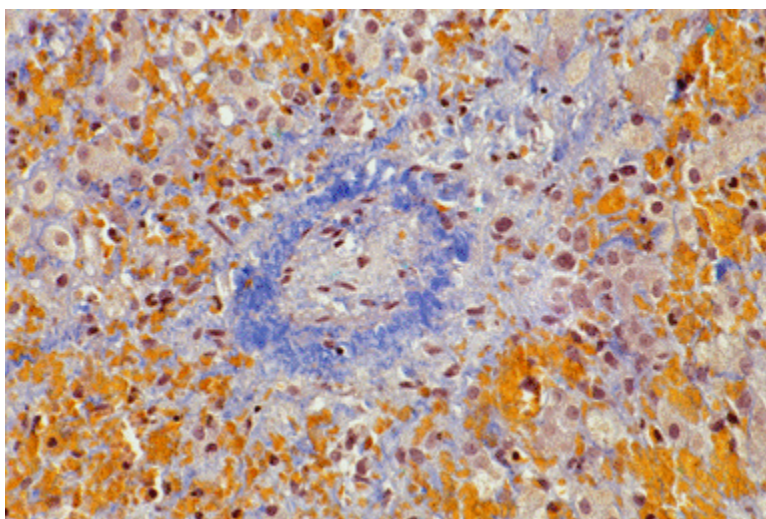

Figure 1. Hepatic biopsy showing vascular obliteration, perivenular fibrosis, zone 3 fibrosis, and hepatocyte dropout from a girl who presented at age five months with hepatomegaly and ascites (Picro-Mallory stain 100x)

- **More comprehensive genomic testing** (when available) including exome sequencing and genome sequencing may be considered if single-gene testing (and/or use of a multigene panel that includes *SP110*) fails to confirm a diagnosis in an individual with features of VODI. Such testing may provide or suggest a diagnosis not previously considered (e.g., mutation of a different gene or genes that results in a similar clinical presentation).

For an introduction to comprehensive genomic testing click [here](#). More detailed information for clinicians ordering genomic testing can be found [here](#).

Table 1. Molecular Genetic Testing Used in Hepatic Venous Occlusive Disease with Immunodeficiency

Gene ¹	Method	Proportion of Probands with Pathogenic Variants ² Detectable by Method
<i>SP110</i>	Sequence analysis ³	13/13 (100%) ⁴
	Gene-targeted deletion/duplication analysis ⁵	Unknown ⁶

1. See Table A. Genes and Databases for chromosome locus and protein.

2. See Molecular Genetics for information on allelic variants detected in this gene.

3. Sequence analysis detects variants that are benign, likely benign, of uncertain significance, likely pathogenic, or pathogenic. Variants may include small intragenic deletions/insertions and missense, nonsense, and splice site variants; typically, exon or whole-gene deletions/duplications are not detected. For issues to consider in interpretation of sequence analysis results, click [here](#).

4. All pathogenic variants identified to date are in exons 2, 4, 5 and 8 with the most common being the c.642delC found in the Lebanese population [Roscioli et al 2006, Ruga et al 2006, Cliffe et al 2012, Wang et al 2012].

5. Gene-targeted deletion/duplication analysis detects intragenic deletions or duplications. Methods used may include quantitative PCR, long-range PCR, multiplex ligation-dependent probe amplification (MLPA), and a gene-targeted microarray designed to detect single-exon deletions or duplications.

6. No data on detection rate of gene-targeted deletion/duplication analysis are available

Clinical Characteristics

Clinical Description

Hepatic veno-occlusive disease with immunodeficiency (VODI) is a primary immunodeficiency associated with terminal hepatic lobular vascular occlusion and hepatic lobule zone 3 fibrosis. All children in the cohort from Sydney, Australia presented prior to age six months, the majority with sequelae of the immunodeficiency either alone or concurrently with features of hepatic veno-occlusive disease (hVOD) (see Table 2).

Immunodeficiency is characterized by severe hypogammaglobulinemia, clinical evidence of T-cell immunodeficiency with normal numbers of circulating T and B cells, absent lymph node germinal centers, and absent tissue plasma cells [Roscioli et al 2006]. Bacterial and opportunistic infections including *Pneumocystis jirovecii* infection, mucocutaneous candidiasis, and enteroviral or cytomegalovirus infections occur.

Hepatic veno-occlusive disease (hVOD). Ninety percent of the children with VODI present *ab initio* either with hepatomegaly (83% with preceding infection) or hepatic failure (53% with preceding infection). Typically, an infant has been unwell for several weeks, has become tachypneic, is failing to thrive, is admitted with interstitial pneumonitis caused by *Pneumocystis jirovecii*, is found to be jaundiced with ascites, has hypogammaglobulinemia and thrombocytopenia, and has evidence of hVOD.

Neurologic. Overall, 30% of children with VODI had neurologic involvement; none of the individuals were reported to have veno-occlusive disease of the brain. Four individuals (sister of B II.1 and B II.2 [Table 3] and 3 unrelated children) had multiorgan failure associated with extensive cerebral necrosis on postmortem examination. A striking finding is the presence of cerebrospinal leukodystrophy in three individuals (20%) with VODI. Individual 5 had a leukodystrophy of unknown etiology and individual 6 developed this complication after a CMV-related gastroenteritis. In individual A II.1, the initial diagnosis of a cerebrovascular accident with a right-sided cerebral white matter lesion – presumed to be *Toxoplasma* or a porencephalic cyst – was revised as more consistent with cerebrospinal leukodystrophy. Individual B II.2 remained well on intravenous immunoglobulin (IVIG) and cotrimoxazole prophylaxis until age 18 years when she suddenly developed paraparesis and urinary retention associated with cerebral lesions. No infective cause or evidence of veno-occlusive disease was found on extensive investigation. There was partial response to high-dose IVIG and steroid therapy, suggesting an inflammatory etiology [MW Lin and M Wong, personal communication].

Other features. Infants and children with VODI do not have dysmorphic features. Thrombocytopenia is frequent at presentation but may improve with resolution of the hVOD. One child had the syndrome of inappropriate ADH secretion, presumably as a manifestation of his cerebral leukodystrophy.

Morbidity/mortality. VODI is associated with 100% mortality in the first year of life if unrecognized and untreated with IVIG or subcutaneous immunoglobulin (SCIG) replacement and *Pneumocystis jirovecii* prophylaxis, and a 90% mortality overall by the mid-teenage years [Roscioli et al 2006]. However, there have been only three deaths among eight recently ascertained affected individuals older than age one year, representing a markedly improved prognosis with early recognition and treatment [Cliffe et al 2012]. Should hVOD recovery occur, recurrence of hVOD appears to be prevented by continuation of IVIG and *Pneumocystis jirovecii* prophylaxis. However, there may be an ongoing risk for neurologic inflammatory complications (B II.2). One child (Individual A II.1, Table 3) died following recurrence of hVOD after bone marrow transplantation at age six years. Table 2 summarizes the clinical and immunologic features of the 20 individuals from Sydney with the clinical diagnosis of VODI (including the 11 individuals who were able to be investigated by molecular analysis confirming the presence of *SP110* pathogenic variants) and eight newly ascertained individuals [Cliffe et al 2012].

Table 2. Clinical and Immunologic Features of Hepatic Veno-Occlusive Disease with Immunodeficiency

Clinical Features	Individuals from Sydney w/VODI ¹	Comments	Newly Ascertained Individuals w/VODI w/Novel Pathogenic Variants ²
Presenting <6 months	20/20 (100%)		7/8
Hepatic failure at initial presentation	4/20 (20%)	1/12 post-HSCT 3/12 no obvious precipitant	0/8
Hepatomegaly at initial presentation	9/20 (45%)	3/6 <i>P. jirovecii</i> 2/6 hepatomegaly w/out SOS	6/8 1/8 enterovirus & disseminated cytomegalovirus ³
<i>P. jirovecii</i> infection	12/20 (60%)	7/12 proven 5/12 suspected	1/8 suspected ³ 1/8 proven ⁴
Mucocutaneous candidiasis	2/20 (10%)		1/8
Other features	1/20 (5%)	By age 19 years	1/8 lung fibrosis ⁵
Death	19/20 (95%)		3/8 (38%)
Recovery from initial SOS	4/20 (20%)	1 completely well 1 chronic liver disease requiring hepatic transplantation 1 SOS post-HSCT 1 developmental disability, chronic aspiration	4/8
Neurologic abnormalities	6/20 (35%)	4/7 cerebral infarction 2/7 leukodystrophy	1/8 leukodystrophy
Panhypogammaglobulinemia	19/19 (100%)	1/18 loss of normal immunoglobulins at age 4 mos	5/5 tested 1/5 low normal levels of IgA & IgM after commencing IVIG
Normal number of lymphocytes	10/11 (92%)		8/8
Normal NK cells	12/12 (100%)		3/3 ^{3, 4, 5}
Decreased intracytoplasmic IFN- γ , IL-2, IL-4, IL-10	4/5 (80%)	Low levels at 4 hrs, normal/increased levels at 48 hrs	1/1 ³
Decreased number of memory T & B cells	3/4 (75%)		2/3 ⁶

HSCT = hematopoietic stem cell transplantation

IVIG = intravenous immunoglobulin

SOS = sinusoidal obstruction syndrome

1. Table modified from Roscioli et al [2006]

2. Cliffe et al [2012]

3. See Table 3, Affected individual 1

4. See Table 3, Affected individual 4

5. See Table 3, Affected individual 2

6. Memory T and B cells were present in affected individual 1 (see Table 3)

Table 3 outlines clinical features in individuals with identified homozygous *SP110* pathogenic variants [Roscioli et al 2006, Cliffe et al 2012, Wang et al 2012, Ganaiem et al 2013].

Table 3. Clinical Features of Individuals Homozygous for *SP110* Pathogenic Variants

Affected Individual	<i>SP110</i> (LRG_109) Pathogenic Variant	Presentation	Serum Igs	Memory T/B Cells	T Cell Cytokines	Clinical Findings	Deceased
A II.1 ¹ Lebanese	c.642delC in exon 5	Age 5 mos: immunodeficiency, thrombocytopenia, SOS	↓	N/A	N/A	Left hemiparesis ² , recurrent hVOD w/ GVHD post-HSCT	Yes
B II.1 ¹ Lebanese		Age 7 mos: immunodeficiency	↓	N/A	N/A	Chronic lung disease secondary to recurrent aspiration	Yes (age 19 yrs)
B II.2 ¹ Lebanese		Age 6 mos: hepatosplenomegaly, ascites, SOS	↓	↓	↓	Well until 18 yrs (developed paraparesis, urinary retention, cerebral lesions)	No
C II.1 ¹ Lebanese		Age 4 mos: hepatosplenomegaly, ascites, SOS, thrombocytopenia, mucocutaneous candidiasis	↓	↓	↓	Chronic liver disease, portal hypertension post-hepatic transplantation	Yes
D II.1 ¹ Lebanese		Age 3 mos: hepatosplenomegaly, ascites, SOS	↓ ³	↓	↓	Hemophagocytic syndrome post-hepatic transplantation	Yes
16 ⁴ Lebanese	c.642delC in exon 5	Age 3 mos: hepatosplenomegaly, ascites, SOS	↓	↓	↓	Pulmonary hemorrhage, multiorgan failure	Yes
5 ⁴ Lebanese	c.642delC in exon 5	Age 3 mos, respiratory distress	↓	↓	N/A	SIADH, idiopathic cerebrospinal leukodystrophy	No
6 ⁴ Lebanese	c.642delC in exon 5	Age 3 mos: chronic cough, diarrhea Age 8 yrs: hepatosplenomegaly Age ≥12 yrs: hVOD	↓	N/A	N/A	Idiopathic left frontal lobe calcified cyst, epilepsy, CMV colitis, post-diarrheal encephalomyelitis w/lower limb paralysis, cerebrospinal leukodystrophy, esophageal candidiasis, duodenal lymphocytic infiltrate	No
7 ⁴ Lebanese	c.642delC presumed ⁵	Age 2 mos: chronic diarrhea, failure to thrive, middle ear & respiratory infections, hepatosplenomegaly, thrombocytopenia	N/A	N/A	N/A	Microcephaly, hepatic biopsy consistent w/SOS	Yes, 11 mos from diarrhea leading to septic shock

Table 3. continued from previous page.

Affected Individual	SP110 (LRG_109) Pathogenic Variant	Presentation	Serum Igs	Memory T/B Cells	T Cell Cytokines	Clinical Findings	Deceased
8 ⁴ Lebanese	c.642delC presumed ⁵	Age 5 mos: upper respiratory illness Age 8 mos: chronic diarrhea, hepatomegaly, thrombocytopenia	N/A	N/A	N/A	Hepatic biopsy consistent w/SOS	Yes, 3.5 yrs from diarrhea leading to septic shock
9 ⁴ Lebanese	c.642delC presumed ⁵	Age 2 mos: ascites, hepatomegaly, anemia, thrombocytopenia	N/A	N/A	N/A	Hepatic biopsy consistent w/SOS	Yes, 2.5 mos from otitis, diarrhea, pneumonia
E.I.1 ¹ Lebanese	c.40delC in exon 2	Age 3 mos: immunodeficiency, thrombocytopenia, hepatosplenomegaly w/out definite evidence of SOS	↓	N/A	N/A	Enteroviral & <i>P. jirovecii</i> infection	Yes
4 ⁴ Hispanic	c.78_79delinsAT (p.Ile27Leu) in exon 2	Age 5 mos: hepatosplenomegaly, fever, respiratory distress, pancytopenia	↓	↓	↓	Stable & well	No
1 ⁴ Italian	c.319_325dup GGTGCTT in exon 4	Age 11 mos: hepatosplenomegaly, disseminated CMV, rotavirus gastroenteritis, vulvar abscesses, SOS	↓ initially	↓	N/A	Recovering from hVOD, well	No
2 ⁴ Italian	c.667+1dup exon 5 splice site	Age 3 mos: hepatosplenomegaly, failure to thrive, respiratory distress/ lung fibrosis, diarrhea	↓	↓	N/A	Hepatic biopsy consistent w/ sinusoidal dilatation, moderate central vein & perivenular subsinusoidal fibrosis; stable w/ improvement	No

Table 3. continued from previous page.

Affected Individual	<i>SP110</i> (LRG_109) Pathogenic Variant	Presentation	Serum Igs	Memory T/B Cells	T Cell Cytokines	Clinical Findings	Deceased
3 4 Palestinian Arab	c.373del in exon 4	Age 3 mos: diagnosis of VODI confirmed w/ cascade testing prior to illness onset. No hepatomegaly or liver function abnormalities	N/A	N/A	N/A	Stable & well	No

Modified from Roscioli et al [2006]

CMV = cytomegalovirus; GVHD = graft-versus-host disease; HSCT = hematopoietic stem cell transplantation; hVOD = hepatic veno-occlusive disease; SIADH = syndrome of inappropriate antidiuretic hormone secretion; SOS = sinusoidal obstruction syndrome

Note: Although families A, B, and C are not known to be related, they are believed to have a common ancestor. Individuals included in the initial homozygosity mapping analysis: A II.1, B II.1, B II.2, C II.1, 16 ('G' in initial analysis), and 5 ('J' in initial analysis).

Affected individual designations are those used in the articles cited.

1. Roscioli et al [2006]

2. Secondary to cerebral white matter abnormality

3. IgA and IgM serum concentrations increased to lower limit of normal while on IVIG.

4. Cliffe et al [2012]

5. The pathogenic variant listed is a known familial variant. While sequence analysis was not performed on this affected individual, c.642delC is presumed to be the pathogenic variant based on the family history.

Genotype-Phenotype Correlations

No significant difference in the clinical manifestations of VODI is observed between individuals with different pathogenic variants.

The one child with an out-of-frame duplication in exon 4 (Individual 1, Table 3) presented at age 11 months (later than average) with disseminated CMV infection, which has not been noted in other children with VODI. In addition, the numbers of memory T and B cells were normal and intracellular cytokine production was normal – findings not observed in other children with VODI.

Penetrance

Penetrance for the combined B- and T-cell immunodeficiency has been 100% in individuals confirmed to have VODI caused by pathogenic variants in *SP110*. Likewise, hVOD has been described in all probands or their affected sibs.

Approximately 10% of children with VODI, ascertained at a young age because of an affected sib and treated early in the disease course with IVIG, may manifest immunodeficiency only at presentation.

Nomenclature

Hepatic veno-occlusive disease alone was known previously as Jamaican bush tea disease due to a dietary and geographic association. This term is now superseded by hepatic veno-occlusive disease (hVOD) or sinusoidal obstruction syndrome (SOS), terms less limiting given the occurrence of hVOD worldwide and it being secondary to other precipitants. The combination of hVOD and a combined immunodeficiency is termed VODI.

Prevalence

VODI was described originally in Australians of Lebanese origin by Mellis & Bale [1976]. Subsequently, the majority of children reported with VODI have been of Lebanese origin. The prevalence of VODI in the Lebanese population of Sydney, Australia has been calculated at one in 2,500 [Roscioli et al 2006]. Unpublished data from

Australia and Lebanon suggest that VODI associated with the *SP110* exon 5 pathogenic variant c.642delC is found not infrequently in families of Lebanese background, especially in association with consanguinity. This in turn suggests that the diagnosis has been missed in expatriate Lebanese communities.

The prevalence of VODI in children of non-Lebanese origin is unknown; however, the following reports suggest that the VODI phenotype is observed in other populations. Additional reports of VODI:

- A simplex case of VODI (i.e., a single occurrence in a family) with humoral and cellular immunodeficiency in the Spanish literature
- Two Italian children with VODI [Ruga et al 2006, Cliffe et al 2012]
- A Hispanic child with VODI from the United States [Cliffe et al 2012, Wang et al 2012]

Genetically Related (Allelic) Disorders

No allelic Mendelian disorders for *SP110* or contiguous-gene disorders including the *SP110* region associated with hVOD or immunodeficiency have been described.

Differential Diagnosis

Although sinusoidal obstruction syndrome in association with severe combined immunodeficiency (SCID) was described in an individual reported by Washington et al [1993], and in one postmortem HIV cohort reported by Buckley & Hutchins [1995], the lack of a recognized and replicated association of immunodeficiency with hepatic veno-occlusive disease (hVOD) in other classes of immunodeficiency suggests that hVOD may be a primary feature of VODI rather than secondary to an immunodeficiency per se.

The primary differential diagnosis for hVOD alone would be environmental alkaloid or sinusoidal cell toxicity. However, hVOD has also been reported in association with alcoholic cirrhosis [Kishi et al 1999], [ataxia-telangiectasia](#) [Srisirojanakorn et al 1999], osteopetrosis [Corbacioglu et al 2006] (see [CLCN7-Related Osteopetrosis](#)), and hypereosinophilic syndrome (OMIM 607685). HIV should also be considered in the differential diagnosis for the immune phenotype.

Previous case-control studies using single-nucleotide polymorphisms (SNPs) have also reported associations between hVOD and SNPs in the carbamoyl phosphate synthetase 1 (*CPS1*) (see [Urea Cycle Disorders Overview](#)), [factor V Leiden \(FVL\)](#), *HFE* (see [HFE-Associated Hereditary Hemochromatosis](#)), and glutathione S-transferase (*GSTM1* and *GSTT1*) genes. Relative risks of 8.6 for the homozygous *HFE* Cys282Tyr allele and 4.12 for the *GSTM1* null allele have been reported [Srivastava et al 2004, Kallianpur 2005, Kallianpur et al 2005]. No independent replication of these findings has been performed.

There has been no report of *SP110* pathogenic variants in individuals described to have hVOD without immunodeficiency.

Management

Evaluations Following Initial Diagnosis

To establish the extent of disease and needs in an individual diagnosed with hepatic veno-occlusive disease with immunodeficiency (VODI), the following evaluations are recommended:

- Assessment of immune function including serum immunoglobulin levels, T- and B-cell numbers and percentages, and T-cell proliferative response to mitogens
- More extensive immune testing for number of memory B and T cells and intracellular cytokine (IL2, IL4, IL6, and IFN γ) responses to stimulation, if available

- Complete blood count
- Assessment of hepatic function (including serum concentrations of aminotransferases, bilirubin, and albumin) and assessment for sequelae of portal hypertension (including anemia and thrombocytopenia)
- Consultation with a clinical geneticist and/or genetic counselor

A clotting profile and a hepatic Doppler ultrasound examination should be undertaken prior to consideration of hepatic biopsy for a histologic diagnosis of hepatic veno-occlusive disease (hVOD). Evidence of impaired clotting and/or portal hypertension contraindicates hepatic biopsy.

Treatment of Manifestations

Hypogammaglobulinemia is treated via intravenous immunoglobulin (IVIG), which should commence at the diagnosis of VODI or in presymptomatic sibs confirmed to have homozygous *SP110* pathogenic variants. An appropriate dose is 0.4 g/kg every four weeks adjusting the dose to maintain a trough IgG level greater than 6 g/L.

***Pneumocystis jirovecii* prophylaxis** with cotrimoxazole pediatric suspension (5 mL = trimethoprim 40 mg and sulfamethoxazole 200 mg) should be ongoing in children with VODI who tolerate this medication. This may be administered as a single daily dose or as a single dose three days per week. The recommended dose is 5 mg trimethoprim per kg (0.625 mL/kg) or 150 mg/M² (3.75 mL/M²).

Infections with specific agents should be treated with appropriate supportive care and antibacterials or antivirals.

Hepatic transplantation may be considered, but appears to have a high rate of complications in the VODI cohort studied to date (see Other).

Bone marrow transplantation. Ganaiem et al [2013] reported that this may be an efficacious treatment modality with appropriate conditioning therapy (see Other).

Prevention of Primary Manifestations

Initiation of regular IVIG at the time of diagnosis to prevent infection related to severe hypogammaglobulinemia and cotrimoxazole prophylaxis to prevent *Pneumocystis jirovecii* infection is appropriate (see Treatment of Manifestations).

Prevention of Secondary Complications

Some evidence suggests that treatment of immunodeficiency early in VODI may reduce the risk for development or recurrence of hVOD.

Surveillance

The following are appropriate:

- Regular surveillance of hepatic function, platelet count, and hemoglobin level in children with VODI as hepatic failure and portal hypertension may occur
- Surveillance of serum and urine electrolytes as the syndrome of inappropriate anti-diuretic hormone (SIADH) may occur
- Measurement of immunoglobulin concentrations prior to IVIG infusions
- Broncho-alveolar lavage to diagnose *Pneumocystis jirovecii* infection; viral cultures or lung function studies as needed
- Cerebrospinal imaging to diagnose leukodystrophy when clinically indicated

Agents/Circumstances to Avoid

Agents known to predispose to hVOD (e.g., cyclophosphamide and senecio alkaloids/bush teas) should be avoided.

Evaluation of Relatives at Risk

It is appropriate to evaluate sibs of a proband who are younger than age 12 months in order to identify as early as possible those who would benefit from initiation of treatment and preventive measures. The majority of children with VODI present before age six months; however, as one child presented at age 11 months, testing should be considered in sibs of a proband who are younger than age 12 months.

Evaluations include:

- Molecular genetic testing if the pathogenic variants in the family are known;
- Serum immunoglobulins, full blood count and liver function tests at birth and repeated at six months if the pathogenic variants in the family are not known.

Penetrance is complete (i.e., 100%) in the individuals with VODI described to date; thus, molecular genetic testing of healthy at-risk sibs of a proband who are older than age 12 months is not recommended.

See Genetic Counseling for issues related to testing of at-risk relatives for genetic counseling purposes.

Pregnancy Management

For an affected pregnant woman, ongoing intravenous immunoglobulin to prevent infection related to severe hypogammaglobulinemia and cotrimoxazole prophylaxis to prevent *Pneumocystis jirovecii* infection is appropriate during pregnancy. There is evidence that early treatment of a baby known to be homozygous for pathogenic *SP110* pathogenic variants may result in improved long-term outcomes.

Therapies Under Investigation

Search [ClinicalTrials.gov](https://clinicaltrials.gov) in the US and [EU Clinical Trials Register](https://clinicaltrialsregister.eu) in Europe for access to information on clinical studies for a wide range of diseases and conditions. Note: There may not be clinical trials for this disorder.

Other

Hepatic VOD (hVOD) has been reported in the Australian cohort with VODI following hematopoietic stem cell transplantation (HSCT); therefore, individuals with VODI are likely to have at least the population risk for hVOD following HSCT. The first successful HSCT was reported by Ganaïem et al [2013] suggesting that this may be an efficacious treatment modality with appropriate conditioning therapy. Ganaïem et al described a consanguineous Arab family with eight affected individuals; five individuals received HSCT, of which three were successful. All five individuals received matched sib or family member bone marrow (4 individuals) or peripheral stem cells (1 individual). All five individuals received conditioning with fludarabine and serotherapy and an alkylating agent (cyclophosphamide, busulfan, or treosulfan). The two individuals who died also received thiotepa, and following engraftment died with hVOD and multiorgan failure. One child has remained well for two years following uncomplicated HSCT in 2014. She was of consanguineous Lebanese background and presented at age four months with probable herpetic hepatitis which initially responded clinically to acyclovir, but then developed florid hVOD following a transfusion. She responded well to IVIG, prophylactic Bactrim™, and defibrotide. She was neurologically normal, but asymptomatic bilateral subdural hematomas were found on routine pre-transplant MRI despite a normal head ultrasound a week prior when coagulation studies and platelets had already normalized. At age six months she underwent an unrelated cord blood transplant with

alemtuzumab, fludarabine, treosulfan and antithymocyte globulin conditioning. Defibrotide was prophylactically continued until two months post transplant. She remains neurologically normal and her MRI scan at age two years showed no anatomic abnormality [M Wong, personal communication].

In 2016, an Australian infant of consanguineous Lebanese background presented at age four months with *Pneumocystis*, CMV infection, and hVOD with hypogammaglobinemia. A homozygous *SP110* pathogenic variant (c.642delC) was identified on molecular genetic testing. At age five months, after control of pneumonitis and hVOD, he received a haplo-identical paternal HSCT after depletion of α/β TCR and CD19+ cells. He received conditioning with fludarabine, treosulfan, and antithymocyte globulin. Defibrotide was given as hVOD prophylaxis. Two months post transplant he was well and had engrafted without GVHD or recurrence of hVOD but with moderate CMV hepatitis. Defibrotide was able to be discontinued at day 60. Both the affected individual and donor were CMV positive prior to transplant. Seventy days following HSCT he developed seizures. MRI showed extensive abnormalities throughout the brain and spinal cord, including areas of edema and ring-like enhancing lesions. CT showed widespread calcifications. CMV retinitis was apparent and both CSF and vitreous were CMV PCR positive [T Cole, J Smart, and T Soosay Raj, personal communication].

Inclusion of defibrotide prophylaxis in the transplant regimen may improve survival. Omission of a second alkylating agent in the conditioning regimen may reduce the risk for transplant-related hVOD.

Genetic Counseling

Genetic counseling is the process of providing individuals and families with information on the nature, mode(s) of inheritance, and implications of genetic disorders to help them make informed medical and personal decisions. The following section deals with genetic risk assessment and the use of family history and genetic testing to clarify genetic status for family members; it is not meant to address all personal, cultural, or ethical issues that may arise or to substitute for consultation with a genetics professional. —ED.

Mode of Inheritance

Hepatic veno-occlusive disease with immunodeficiency (VODI) is inherited in an autosomal recessive manner. Penetrance is complete.

Risk to Family Members

Parents of a proband

- The parents of an affected child are obligate heterozygotes (i.e., carriers of one *SP110* pathogenic variant).
- Heterozygotes (carriers) are asymptomatic and are not at risk of developing the disorder.

Sibs of a proband

- At conception, each sib of an affected individual has a 25% chance of being affected, a 50% chance of being an asymptomatic carrier, and a 25% chance of being unaffected and not a carrier.
- An at-risk sib older than age 12 months and known to be unaffected has a 2/3 risk of being a carrier.
- Heterozygotes (carriers) are asymptomatic and are not at risk of developing the disorder.

Offspring of a proband. The offspring of an individual with hepatic veno-occlusive disease with immunodeficiency are obligate heterozygotes (carriers) for a pathogenic variant in *SP110*.

Other family members of a proband. Each sib of the proband's parents is at a 50% risk of being a carrier of an *SP110* pathogenic variant.

Carrier Detection

Carrier testing for at-risk relatives requires prior identification of the *SP110* pathogenic variants in the family.

Related Genetic Counseling Issues

See Management, Evaluation of Relatives at Risk for information on evaluating at-risk relatives younger than age 12 months for the purpose of early diagnosis and treatment.

Family planning

- The optimal time for determination of genetic risk, clarification of carrier status, and discussion of the availability of prenatal/preimplantation genetic testing is before pregnancy.
- It is appropriate to offer genetic counseling (including discussion of potential risks to offspring and reproductive options) to young adults who are affected, are carriers, or are at risk of being carriers.

DNA banking. Because it is likely that testing methodology and our understanding of genes, allelic variants, and diseases will improve in the future, consideration should be given to banking DNA from probands in whom a molecular diagnosis has not been confirmed (i.e., the causative genetic alteration/s are unknown).

Prenatal Testing and Preimplantation Genetic Testing

Once the *SP110* pathogenic variants have been identified in an affected family member, prenatal testing for a pregnancy at increased risk and preimplantation genetic testing for VODI are possible.

Resources

GeneReviews staff has selected the following disease-specific and/or umbrella support organizations and/or registries for the benefit of individuals with this disorder and their families. GeneReviews is not responsible for the information provided by other organizations. For information on selection criteria, click [here](#).

- **International Patient Organization for Primary Immunodeficiencies (IPOPI)**
United Kingdom
Phone: +44 01503 250 668
Fax: +44 01503 250 668
Email: info@ipopi.org
ipopi.org
- **Jeffrey Modell Foundation/National Primary Immunodeficiency Resource Center**
Email: info@jmfworld.org
info4pi.org
- **European Society for Immunodeficiencies (ESID) Registry**
Email: esid-registry@uniklinik-freiburg.de
ESID Registry

Molecular Genetics

Information in the Molecular Genetics and OMIM tables may differ from that elsewhere in the GeneReview: tables may contain more recent information. —ED.

Table A. Hepatic Veno-Occlusive Disease with Immunodeficiency: Genes and Databases

Gene	Chromosome Locus	Protein	Locus-Specific Databases	HGMD	ClinVar
<i>SP110</i>	2q37.1	Sp110 nuclear body protein	SP110 database SP110base	SP110	SP110

Data are compiled from the following standard references: gene from [HGNC](#); chromosome locus from [OMIM](#); protein from [UniProt](#). For a description of databases (Locus Specific, HGMD, ClinVar) to which links are provided, click [here](#).

Table B. OMIM Entries for Hepatic Veno-Occlusive Disease with Immunodeficiency ([View All in OMIM](#))

235550	HEPATIC VENOOCCLUSIVE DISEASE WITH IMMUNODEFICIENCY; VODI
604457	NUCLEAR BODY PROTEIN SP110; SP110

Gene structure. *SP110* encodes three major isoforms:

- Sp110 isoform A, [NM_004509.3](#) (average mass 78.438 kd; transcript does not include exon 17)
- Isoform B, [NM_004510.3](#) (average mass 61.940 kd; transcript includes an alternate exon 15 and terminates within exon 15)
- Isoform C, [NM_080424.2](#) (average mass 81.211 kd; full-length transcript including exon 17 and terminating at exon 19)

Pathogenic variants. See Table 4. The majority of these pathogenic variants cause a frameshift with consequent protein truncation. The c.642delC pathogenic variant has been identified in multiple probands of Lebanese ancestry [Roscioli et al 2006, Cliffe et al 2012].

Table 4. *SP110* Pathogenic Variants Discussed in This *GeneReview*

DNA Nucleotide Change (Alias ¹)	Exon	Predicted Protein Change	Reference	Reference Sequences
c.40delC	2	p.Gln14SerfsTer25	Roscioli et al [2006]	NM_080424.2 NP_536349.2
c.78_79delinsAT (78_79CA>AT)	2	p.Ile27Leu	Cliffe et al [2012], Wang et al [2012]	
c.319_325dupGGTGCTT	4	p.Ser109TrpfsTer5	Ruga et al [2006], Cliffe et al [2012]	
c.373delA	4	p.Thr125LeufsTer3	Cliffe et al [2012], Ganaiem et al [2013]	
c.642delC	5	p.Pro214ProfsTer14	Roscioli et al [2006]	
c.667+1dupG	5	NA	Cliffe et al [2012]	

Variants listed in the table have been provided by the authors. *GeneReviews* staff have not independently verified the classification of variants.

GeneReviews follows the standard naming conventions of the Human Genome Variation Society ([varnomen.hgvs.org](#)). See [Quick Reference](#) for an explanation of nomenclature.

NA = not applicable

1. Variant designation that does not conform to current naming conventions

Normal gene product. Sp110 is expressed primarily in leukocytes and spleen; it is induced by interferon gamma and all-trans retinoic acid (ATRA). SP110 isoform B has been described as showing activity as a potent transcriptional co-repressor of retinoic acid receptor alpha (RARα) perhaps via competitive exclusion of activators at receptor [Watashi et al 2003].

The Sp110 nuclear body protein is a member of the Sp100/Sp140 promyelocytic leukemia nuclear body (PML NB) protein family. The protein has an Sp100 domain (amino acids 6-159), which is involved in dimerization with other Sp100 family proteins, a nuclear localization signal (amino acids 288-306) and a nuclear hormone interaction domain (LXXLL type), which may act as an ATRA response element. Other domains that are common features of modular proteins involved in chromatin-mediated gene transcription include a SAND domain (amino acids 452-532), a plant homeobox domain (amino acids 537-577), and a bromodomain (amino acids 606-674) [Bloch et al 2000].

The Sp110 nuclear body protein is associated with the PML NB, a nuclear macromolecular complex, which is deployed to areas of active host or viral DNA replication, transcription, and repair and has been reported to be involved in apoptosis, cell cycle control, and the immune response.

Abnormal gene product. EBV-transformed B cells from an individual with VODI and a homozygous inactivating *SP110* variant have shown an absence of nuclear Sp100-specific immunolabeling in a setting of normal numbers of PML nuclear bodies. This finding is consistent with Sp110 protein having an important role in the immune response without being essential for PML nuclear body formation [Roscioli et al 2006].

Most pathogenic variants associated with VODI are loss-of-function variants. The c.78_79delinsAT (p.Ile27Leu) pathogenic variant occurs at the highly conserved p.Ile27 within the highly conserved Sp100 domain (see **Normal gene product**). The c.78_79delinsAT (p.Ile27Leu) pathogenic variant greatly reduces Sp110 stability [Cliffe et al 2012].

Pathophysiology. It is currently unknown whether the hVOD is a direct manifestation of *SP110* sequence variants, related to altered apoptosis in the hepatic sinusoid, or secondary to infection; however, hVOD appears to develop after infections occur.

References

Literature Cited

- Bloch DB, Nakajima A, Gulick T, Chiche JD, Orth D, de La Monte SM, Bloch KD. Sp110 localizes to the PML-Sp100 nuclear body and may function as a nuclear hormone receptor transcriptional coactivator. *Mol Cell Biol.* 2000;20:6138–46. PubMed PMID: 10913195.
- Buckley JA, Hutchins GM. Association of hepatic veno-occlusive disease with the acquired immunodeficiency syndrome. *Mod Pathol.* 1995;8:398–401. PubMed PMID: 7567938.
- Cliffe ST, Bloch DB, Suryani S, Kamsteeg EJ, Avery DT, Palendira U, Church JA, Wainstein BK, Trizzino A, Lefranc G, Akatcherian C, Megarbané A, Gilissen C, Moshous D, Reichenbach J, Misbah S, Salzer U, Abinun M, Ong PY, Stepensky P, Ruga E, Ziegler JB, Wong M, Tangye SG, Lindeman R, Buckley MF, Roscioli T. Clinical, molecular, and cellular immunologic findings in patients with SP110-associated veno-occlusive disease with immunodeficiency syndrome. *J Allergy Clin Immunol.* 2012;130:735–742.e6. PubMed PMID: 22621957.
- Corbacioglu S, Honig M, Lahr G, Stohr S, Berry G, Friedrich W, Schulz AS. Stem cell transplantation in children with infantile osteopetrosis is associated with a high incidence of VOD, which could be prevented with defibrotide. *Bone Marrow Transplant.* 2006;38:547–53. PubMed PMID: 16953210.
- Ganaiem H, Eisenstein EM, Tenenbaum A, Somech R, Simanovsky N, Roscioli T, Weintraub M, Stepensky P. The role of hematopoietic stem cell transplantation in SP110 associated veno-occlusive disease with immunodeficiency syndrome. *Pediatr Allergy Immunol.* 2013;24:250–6. PubMed PMID: 23448538.
- Kallianpur AR. Genomic screening and complications of hematopoietic stem cell transplantation: has the time come? *Bone Marrow Transplant.* 2005;35:1–16. PubMed PMID: 15489868.

- Kallianpur AR, Hall LD, Yadav M, Byrne DW, Speroff T, Dittus RS, Haines JL, Christman BW, Summar ML. The hemochromatosis C282Y allele: a risk factor for hepatic veno-occlusive disease after hematopoietic stem cell transplantation. *Bone Marrow Transplant.* 2005;35:1155–64. PubMed PMID: 15834437.
- Kishi M, Maeyama S, Ogata S, Koike J, Uchikoshi T. Hepatic veno-occlusive lesions in severe alcoholic hepatitis and alcoholic liver cirrhosis: a comparative histopathological study in autopsy cases. *Alcohol Clin Exp Res.* 1999;23:47S–51S. PubMed PMID: 10235278.
- Mellis C, Bale PM. Familial hepatic venoocclusive disease with probable immune deficiency. *J Pediatr.* 1976;88:236–42. PubMed PMID: 1249685.
- Roscioli T, Cliffe ST, Bloch DB, Bell CG, Mullan G, Taylor PJ, Sarris M, Wang J, Donald JA, Kirk EP, Ziegler JB, Salzer U, McDonald GB, Wong M, Lindeman R, Buckley MF. Mutations in the gene encoding the PML nuclear body protein Sp110 are associated with immunodeficiency and hepatic veno-occlusive disease. *Nat Genet.* 2006;38:620–2. PubMed PMID: 16648851.
- Ruga EM, Guariso G, Antiga LD, Guido M, Fassan M, Elia RD, Ziegler JB, Roscioli T, Cliffe ST, Buckley MF, Zancan L. Hepatic veno-occlusive disease with immunodeficiency syndrome: case report. Budapest, Hungary: 12th Meeting of the European Society for Immunodeficiencies. 2006.
- Srisirirojanakorn N, Finegold MJ, Gopalakrishna GS, Klish WJ. Hepatic veno-occlusive disease in ataxia-telangiectasia. *J Pediatr.* 1999;134:786–8. PubMed PMID: 10356154.
- Srivastava A, Poonkuzhali B, Shaji RV, George B, Mathews V, Chandy M, Krishnamoorthy R. Glutathione S-transferase M1 polymorphism: a risk factor for hepatic venoocclusive disease in bone marrow transplantation. *Blood.* 2004;104:1574–7. PubMed PMID: 15142875.
- Wang T, Ong P, Roscioli T, Cliffe ST, Church JA. Hepatic veno-occlusive disease with immunodeficiency (VODI): first reported case in the U.S. and identification of a unique mutation in Sp110. *Clin Immunol.* 2012;145:102–7. PubMed PMID: 22982295.
- Washington K, Gossage DL, Gottfried MR. Pathology of the liver in severe combined immunodeficiency and DiGeorge syndrome. *Pediatr Pathol.* 1993;13:485–504. PubMed PMID: 8372033.
- Watashi K, Hijikata M, Tagawa A, Doi T, Marusawa H, Shimotohno K. Modulation of retinoid signaling by a cytoplasmic viral protein via sequestration of Sp110b, a potent transcriptional corepressor of retinoic acid receptor, from the nucleus. *Mol Cell Biol.* 2003;23:7498–509. PubMed PMID: 14559998.

Chapter Notes

Revision History

- 12 January 2017 (sw) Comprehensive update posted live
- 3 July 2013 (me) Comprehensive update posted live
- 15 September 2009 (me) Comprehensive update posted live
- 21 February 2007 (me) Review posted live
- 29 November 2006 (mb) Original submission

License

GeneReviews® chapters are owned by the University of Washington. Permission is hereby granted to reproduce, distribute, and translate copies of content materials for noncommercial research purposes only, provided that (i) credit for source (<http://www.genereviews.org/>) and copyright (© 1993-2024 University of Washington) are included with each copy; (ii) a link to the original material is provided whenever the material is published elsewhere on the Web; and (iii) reproducers, distributors, and/or translators comply with the [GeneReviews® Copyright Notice and Usage Disclaimer](#). No further modifications are allowed. For clarity, excerpts of GeneReviews chapters for use in lab reports and clinic notes are a permitted use.

For more information, see the [GeneReviews® Copyright Notice and Usage Disclaimer](#).

For questions regarding permissions or whether a specified use is allowed, contact: admasst@uw.edu.