

U.S. National Library of Medicine National Center for Biotechnology Information **NLM Citation:** Callewaert BL, Urban Z. *ELN*-Related Cutis Laxa. 2022 Sep 29. In: Adam MP, Feldman J, Mirzaa GM, et al., editors. GeneReviews[®] [Internet]. Seattle (WA): University of Washington, Seattle; 1993-2024. **Bookshelf URL:** https://www.ncbi.nlm.nih.gov/books/



ELN-Related Cutis Laxa

Synonym: Autosomal Dominant Cutis Laxa Type 1 (ADCL1) Bert L Callewaert, MD, PhD¹ and Zsolt Urban, PhD² Created: September 29, 2022.

Summary

Clinical characteristics

ELN-related cutis laxa is characterized by generalized cutis laxa (ranging from generalized skin redundancy causing excessive skin folds to skin hyperextensibility without obvious skin folds) and distinctive facial features that may become more prominent with age. Other common findings are joint hyperlaxity in infancy and increasing risk of inguinal hernia at all ages. Progressive findings that may be present as early as childhood include ptosis, aortic root dilatation, and emphysema.

Diagnosis/testing

The diagnosis of *ELN*-related cutis laxa is established in a proband with suggestive findings and a heterozygous pathogenic (or likely pathogenic) variant in *ELN* identified by molecular genetic testing.

Management

Treatment of manifestations: There is no cure for *ELN*-related cutis laxa. Experience in treating individuals with *ELN*-related cutis laxa is very limited. Supportive care to improve quality of life, maximize function, and reduce complications is recommended and ideally involves multidisciplinary care by specialists in general surgery, cardiothoracic surgery, cardiology, pulmonology, urology, physical therapy, ophthalmology, and medical genetics.

Surveillance: Monitor for known problems (e.g., inguinal hernias, joint hypermobility and pain) and new issues that may require interventions (e.g., ptosis, aortic root dilatation, emphysema, bladder diverticula).

Agents/circumstances to avoid: Positive pressure ventilation unless needed for life-threatening conditions; contact with people with respiratory infections; tobacco smoking; isometric exercise (which causes an increase in blood pressure); contact sports or activities that increase the risk for blunt abdominal trauma and/or joint injury or pain; sunbathing or tanning in order to preserve residual skin elasticity.

Author Affiliations: 1 Center for Medical Genetics, Ghent University Hospital, Ghent, Belgium; Email: bert.callewaert@ugent.be. 2 Department of Human Genetics, University of Pittsburgh Graduate School of Public Health, Pittsburgh, Pennsylvania; Email: urbanz@pitt.edu.

Copyright © 1993-2024, University of Washington, Seattle. GeneReviews is a registered trademark of the University of Washington, Seattle. All rights reserved.

Pregnancy management: Perinatal complications for mothers with *ELN*-related cutis laxa or affected neonates have not been reported to date. Nonetheless, recommended evaluations for women with *ELN*-related cutis laxa before conception and during pregnancy are pulmonary function testing and cardiovascular assessment (including aortic root diameter). Continued cardiac surveillance for six months post partum is also recommended. Additionally, women taking a beta-blocker should continue it during pregnancy; however, some other classes of medications, such as angiotensin receptor-blocking agents, are teratogenic and should be discontinued or changed to beta-blocking agents, given the increased risk for teratogenicity typically related to second- and third-trimester exposure.

Genetic counseling

ELN-related cutis laxa is inherited in an autosomal dominant manner. About one third of individuals diagnosed with *ELN*-related cutis laxa have an affected parent; about two thirds of affected individuals have the disorder as the result of a *de novo ELN* pathogenic variant. Each child of an individual with *ELN*-related cutis laxa has a 50% chance of inheriting the pathogenic variant. Once the *ELN* pathogenic variant has been identified in an affected family member, prenatal and preimplantation genetic testing are possible.

Diagnosis

No consensus clinical diagnostic criteria for *ELN*-related cutis laxa have been published.

Suggestive Findings

ELN-related cutis laxa should be suspected in individuals with the following clinical findings and family history.

Clinical findings include generalized cutis laxa (ranging from generalized skin redundancy causing excessive skin folds to skin hyperextensibility without obvious skin folds) (Figure 1) with or without the following:

- Present at birth
 - Inguinal hernia, with increased risk at all ages
 - Joint hyperlaxity
- Progressive (may be present as early as childhood)
 - Aortic root dilatation
 - Emphysema
 - Ptosis (eyelid drooping that can be caused by skin laxity)
 - Facial characteristics that may become more prominent with age: large ears, convex nasal ridge, long philtrum, aged appearance (Figure 1)

Note: The skin is hyperextensible if it can be stretched more than a standardized cutoff in three of the following areas: 1.5 cm for the distal part of the forearms and the dorsum of the hands; 3 cm for neck, elbows, and knees.

Family history is consistent with autosomal dominant inheritance (e.g., affected males and females in multiple generations). Absence of a known family history does not preclude the diagnosis.

Establishing the Diagnosis

The diagnosis of *ELN*-related cutis laxa **is established** in a proband with suggestive findings and a heterozygous pathogenic (or likely pathogenic) variant in *ELN* identified by molecular genetic testing (see Table 1).

Note: (1) Per ACMG/AMP variant interpretation guidelines, the terms "pathogenic variants" and "likely pathogenic variants" are synonymous in a clinical setting, meaning that both are considered diagnostic, and both can be used for clinical decision making [Richards et al 2015]. Reference to "pathogenic variants" in this section

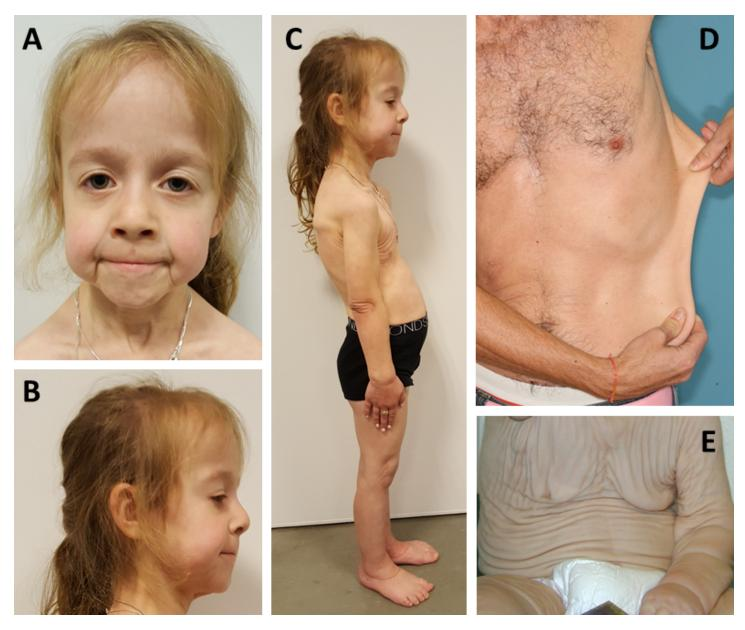

Figure 1. Findings in individuals with ELN-related cutis laxa

A, B, C. Girl age six years with generalized cutis laxa and typical facial features (convex nasal ridge, sagging cheeks, large ears, long philtrum, and increased folds of the perioral skin). Posture shows hyperlordosis.

- D. Man age 39 years with hyperextensible skin without obvious skin folds
- E. Boy age 18 months with generalized skin redundancy causing excessive skin folds

Figure 1A reprinted with permission from Beyens et al [2021a]; Figure 1D reprinted from Hadj-Rabia et al [2013]

is understood to include any likely pathogenic variants. (2) Identification of a heterozygous *ELN* variant of uncertain significance does not establish or rule out a diagnosis.

Because the phenotype of *ELN*-related cutis laxa may be difficult to distinguish from many other inherited disorders with cutis laxa, recommended molecular genetic testing approaches include use of a **multigene panel** or **comprehensive genomic testing**.

Note: Single-gene testing (sequence analysis of *ELN*, followed by gene-targeted deletion/duplication analysis) is rarely useful and typically NOT recommended.

• A cutis laxa multigene panel that includes *ELN* and other genes of interest (see Differential Diagnosis) is most likely to identify the genetic cause of the condition while limiting identification of variants of uncertain significance and pathogenic variants in genes that do not explain the underlying phenotype. Note: (1) The genes included in the panel and the diagnostic sensitivity of the testing used for each gene vary by laboratory and are likely to change over time. (2) Some multigene panels may include genes not associated with the condition discussed in this *GeneReview*. (3) In some laboratories, panel options may include a custom laboratory-designed panel and/or custom phenotype-focused exome analysis that includes genes specified by the clinician. (4) Methods used in a panel may include sequence analysis, deletion/duplication analysis, and/or other non-sequencing-based tests.

For an introduction to multigene panels click here. More detailed information for clinicians ordering genetic tests can be found here.

• **Comprehensive genomic testing** does not require the clinician to determine which gene is likely involved. **Exome sequencing** is most commonly used; **genome sequencing** is also possible.

For an introduction to comprehensive genomic testing click here. More detailed information for clinicians ordering genomic testing can be found here.

Gene ¹	Method	Proportion of Probands with a Pathogenic Variant ² Detectable by Method
	Sequence analysis ³	~100% ^{4, 5}
ELN	Gene-targeted deletion/duplication analysis ⁶	1 family reported ⁷

Table 1. Molecular Genetic Testing Used in ELN-Related Cutis Laxa

1. See Table A. Genes and Databases for chromosome locus and protein.

2. See Molecular Genetics for information on variants detected in this gene.

3. Sequence analysis detects variants that are benign, likely benign, of uncertain significance, likely pathogenic, or pathogenic. Variants may include small intragenic deletions/insertions and missense, nonsense, and splice site variants; typically, exon or whole-gene deletions/duplications are not detected. For issues to consider in interpretation of sequence analysis results, click here.

4. Data derived from the subscription-based professional view of Human Gene Mutation Database [Stenson et al 2020]

5. Percentage should include deep intronic sequencing, as c.2272+20C>G has been reported, resulting in partial retention of the intron [Vodo et al 2015].

6. Gene-targeted deletion/duplication analysis detects intragenic deletions or duplications. Methods used may include a range of techniques such as quantitative PCR, long-range PCR, multiplex ligation-dependent probe amplification (MLPA), and a gene-targeted microarray designed to detect single-exon deletions or duplications.

7. In one family with a complex intragenic *ELN* duplication/triplication with a predicted extended open reading frame, affected individuals had severe emphysema with concomitant risk factors of tobacco use and an M/Z α 1-anti-trypsin genotype [Urban et al 2005]. In retrospect, the presentation in this family is likely not different from that of other individuals with *ELN*-related cutis laxa [Author, unpublished data].

Clinical Characteristics

Clinical Description

ELN-related cutis laxa is characterized by generalized cutis laxa (ranging from generalized skin redundancy causing excessive skin folds to skin hyperextensibility without obvious skin folds) and distinctive facial features that may become more prominent with age. Other common findings are joint hyperlaxity in infancy and increasing risk of inguinal hernia at all ages. Progressive findings that may be present as early as childhood include ptosis, aortic root dilatation, and emphysema.

To date, more than 46 individuals from 23 families have been identified with a pathogenic variant in *ELN* [Tassabehji et al 1998, Zhang et al 1999, Rodriguez-Revenga et al 2004, Urban et al 2005, Szabo et al 2006, Callewaert et al 2011, Hadj-Rabia et al 2013, Vodo et al 2015, Duz et al 2017, Okuneva et al 2019, Xiao et al 2019]. The following description (Table 2) of the phenotypic features associated with *ELN*-related cutis laxa is based on these reports. The phenotype is present at birth and affects males and females equally.

Feature	Frequency						
reature	In nearly all	Common	Infrequent				
Cutis laxa	Х						
Craniofacial characteristics	Х						
Aged appearance	Х						
Hoarse voice	Х						
Joint hypermobility		Х					
Aortic root dilatation		Х					
COPD & emphysema		Х					
Inguinal hernia		Х					
Arterial tortuosity			Х				
Bicuspid aortic valve			Х				

Table 2. ELN-Related Cutis Laxa: Frequency of Select Features

COPD = chronic obstructive pulmonary disease

Findings in Nearly All Individuals

Skin features in *ELN*-related cutis laxa include generalized loose and redundant skin, most prominent in the lower face, axillar, and inguinal regions, usually present at birth [Callewaert et al 2011]. Milder skin manifestations have been reported in adults as skin hyperlaxity [Szabo et al 2006, Hadj-Rabia et al 2013].

Nevertheless, all affected individuals have an aged appearance (see Figure 1), often with sagging eyelids, a convex nasal ridge, a long philtrum, prominent nasolabial folds, and skin redundancy in the chin and neck area. The external ears tend to be large.

Voice. The voice usually sounds hoarse and lower than expected.

Common Findings

Joint hypermobility. Affected individuals may show remarkable joint hypermobility of the small and large joints.

Aortic root dilatation. It has been estimated that up to 55% of affected individuals may develop aortic root aneurysm, with the risk increasing with age [Beyens et al 2021a, Beyens et al 2021b]. Aortic root dilatation has been observed in the first decade [Callewaert et al 2011]. Large diameters of the aortic root (up to 85 mm) and ascending aorta have been described [Szabo et al 2006, Callewaert et al 2011, Hadj-Rabia et al 2013].

Aortic aneurysms are amenable to surgery and there is no evidence of vascular fragility during surgery [Szabo et al 2006, Hadj-Rabia et al 2013].

Aortic dissection has been reported in multiple families as early as in the third decade [Szabo et al 2006]. The risk for aortic dissection has not been established.

Chronic obstructive pulmonary disease (COPD) and emphysema. Up to 35% of all affected individuals develop obstructive lung disease and emphysema, predisposing to airway infections [Beyens et al 2021a, Beyens et al 2021b].

Severe emphysema requiring lung transplantation has been observed in the context of concomitant excessive use of tobacco [Urban et al 2005, Hadj-Rabia et al 2013].

Inguinal hernias may occur and are prone to recurrence after surgery. Wound healing is normal.

Infrequent Findings

Arterial tortuosity. Increased tortuosity of the arteries (mainly of the supra-aortic vasculature) has been incidentally noted but not systematically assessed [Zhang et al 1999].

Bicuspid aortic valve. Three individuals had a bicuspid aortic valve associated with aneurysm formation of the ascending aorta [Callewaert et al 2011].

Other Observations

A splice site variant was reported in exon 25 of *ELN* (c.1708C>T) in an individual with cutis laxa, congenital emphysema, and epilepsy [Graul-Neumann et al 2008]. The facial characteristics do not fit with typical *ELN*-related cutis laxa. The variant was also present in the unaffected father. The variant results in exclusion of exon 25, containing lysine residues important for elastin crosslinking. Alternatively, if exon 25 is not spliced out, the variant creates a stop codon at position 541. The authors hypothesized that differences in expression of the mutated gene accounted for the interfamilial clinical variability. Of note, the c.1708C>T variant has been reported multiple times in individuals with supravalvular aortic stenosis (SVAS) (see Genetically Related Disorders). It is unclear if the variant explains all or part of the phenotype observed in the proband.

Genotype-Phenotype Correlations

No genotype-phenotype correlations have been identified in individuals with *ELN*-related cutis laxa.

Penetrance

ELN-related cutis laxa has 100% penetrance on detailed clinical observation [Hadj-Rabia et al 2013].

Prevalence

ELN-related cutis laxa is extremely rare; fewer than 50 individuals with a molecularly confirmed diagnosis have been reported to date.

While affected individuals have been mostly of European descent, individuals of other ethnicities have been reported, and there is no evidence to suspect ethnic preponderance.

Genetically Related (Allelic) Disorders

Supravalvular aortic stenosis (SVAS, OMIM 185500) is an autosomal dominant condition characterized by the variable presence of arterial stenoses. Stenoses are typically localized above the aortic valve, but may occur elsewhere on large and middle-sized arteries of both systemic and pulmonary circulation. Stenoses can be progressive. There is increased vascular wall stiffness, and affected individuals are prone to arterial hypertension. Associated connective tissue manifestations that may occur include a hoarse voice, inguinal/umbilical hernia, bowel/bladder diverticula, rectal prolapse, joint limitation or laxity, and soft, hyperextensible (rather than lax) skin. Neuromotor development and intellectual capacities are normal [Merla et al 2012].

Pathogenic variants in *ELN* causing SVAS result in haploinsufficiency, and typically induce premature truncation of the *ELN* transcript through introduction of a stop codon or an out-of-frame splicing defect. Most variants are in the first 19 exons, but variants at the C terminus have been reported [Mefford et al 2008, Merla et al 2012].

This differs from the variants causing *ELN*-related cutis laxa, which result in a transcript coding a 3' extended protein that is deposited in the extracellular matrix and acts via a dominant-negative effect [Callewaert et al 2011].

An *ELN* intronic deletion, c.2132-14_2161del (NM_000501.3), has been reported in an individual without features of *ELN*-related cutis laxa but with features of SVAS [Velandia-Piedrahita et al 2020]. The variant was also present in the unaffected father. Two other children of the father died prematurely, probably in the context of SVAS. Complementary DNA analysis indicated three transcripts. Transcript 1 skips the coding region of exon 33 and uses a cryptic splice site in the 3' UTR predicting a protein with a C terminus containing 49 additional residues and lacking the conserved KxxxRKRK motif. Transcript 2 shows the presence of 92 bp of intronic sequence adjacent to exon 32, indicating intron 32 retention. The predicted protein has 17 additional amino acids at the C terminus and disrupts the KxxxRKRK motif. The third transcript predicts consequences at the protein level similar to transcript 2, but shows physiologic splicing of exon 31. Nevertheless, abundance of the different RNA molecules has not been investigated and no protein expression analysis was performed; thus, a haploinsufficiency mechanism for the c.2132-14_2161del variant cannot be ruled out. Familial segregation was incomplete, as the variant was not assessed in the paternal grandparents of the proband.

Williams syndrome (WS) is an autosomal dominant disorder characterized by cardiovascular disease (including SVAS), distinctive facies, connective tissue abnormalities, intellectual disability, a specific cognitive profile, unique personality characteristics, and growth and endocrine abnormalities. WS is caused by a recurrent 7q11.23 contiguous gene deletion of the Williams-Beuren syndrome critical region (WBSCR) that encompasses *ELN*. Hence, deletion of *ELN* contributes to the phenotype of Williams-Beuren syndrome.

7q11.23 duplication syndrome (Williams syndrome region duplication syndrome) is caused by duplication of the 1.5-Mb region most commonly deleted in Williams syndrome. Vascular disease in the 7q11.23 duplication syndrome may include aortic root dilatation.

Differential Diagnosis

			Clinical Findings						
Gene Disorder	Disorder	MOI	Cutis laxa	Emphysema	Aneurysms	ID/D D	Bladder diverticula	Comment	
ALDH18A1	De Barsy syndrome A (ARCL3A) (OMIM 219150)	AR	+	_	_	++	-	Translucent skin (See also	
	ADCL3 (OMIM 616603)	AD	+	-	-	+	-	Neurometabolic Cutis Laxa.)	
ATP6V1A	ARCL2D (OMIM 617403)	AR	++	-	+	+	-	Facial appearance similar to ARCL2A; myopathy, lipodystrophy,	
ATP6V1E1	ARCL2C (OMIM 617402)	AR	++	-	+	+	-	marfanoid habitus, potentially lethal respiratory problems in infancy; no seizures; often no ID. Like ARCL2A, ARCL2D & ARCL2C are CDGs. (See also Neurometabolic Cutis Laxa.)	

Table 3. Disorders to Consider in the Differential Diagnosis of ELN-Related Cutis Laxa

Table 3. continued from previous page.

				C	linical Findin			
Gene	Disorder	MOI	Cutis laxa	Emphysema	Aneurysms	ID/D D	Bladder diverticula	Comment
ATP7A ¹	Occipital horn syndrome (OHS) / Menkes disease (See <i>ATP7A</i> Copper Transport Disorders.)	XL	+	_	+	+	+++	Bony exostoses, intracranial & retinal tortuosity (See also Neurometabolic Cutis Laxa.)
ATP6V0A2	ATP6V0A2-related cutis laxa (ARCL2A)	AR	++	+	-	+	-	See also Neurometabolic Cutis Laxa.
EFEMP1 ²	<i>EFEMP1</i> -related cutis laxa	AR	+	_	_	-	-	Multiple hernias, marfanoid habitus
EFEMP2	<i>EFEMP2</i> -related cutis laxa (ARCL1B)	AR	++	++	+++	-	-	Bone fragility, arachnodactyly, widespread arterial tortuosity
FBLN5	<i>FBLN5</i> -related cutis laxa (ARCL1A & ADCL2)	AR AD	+++	+++	_	_	++	SVAS
GORAB	Gerodermia osteodysplastica (GO) (OMIM 231070)	AR	++	_	_	-	_	See also Neurometabolic Cutis Laxa.
LOX ³	LOX-related cutis laxa	AR	++	+	++	-	-	
LTBP1 ⁴	<i>LTBP1</i> -related cutis laxa (ARCL2E)	AR	+	-	_	-	-	Craniosynostosis, short stature, congenital cardiac defects
LTBP4	<i>LTBP4</i> -related cutis laxa (ARCL1C)	AR	+++	+++	-	-	++	Pulmonary artery stenosis
NBAS	Short stature, optic nerve atrophy, & Pelger-Huet anomaly (SOPH syndrome) (OMIM 614800)	AR	+	_	_	++	-	Hepatopathy, optic atrophy, hypogammaglobulinemia, liver failure during episodes of fever, Pelger-Huet anomaly (See also Neurometabolic Cutis Laxa.)
PTDSS1	Lenz-Majewski syndrome hyperostotic dwarfism (LMS) (OMIM 151050)	AD	+	_	_	+++	Unknown	Early cutis laxa followed by progressive thinning of skin w/ prominent veins; severe brachydactyly & unique facies w/ prominent eyes distinguish LMS in early stages from other forms of cutis laxa. ⁵ (See also Neurometabolic Cutis Laxa.)
PYCR1	De Barsy syndrome B (ARCL3B) (OMIM 614438)	AR	+	_	_	+++	_	Translucent skin; chorea-athetosis (See also Neurometabolic Cutis Laxa.)
	ARCL2B (OMIM 612940)	AR	+	-	_	+++	-	Translucent skin (See also Neurometabolic Cutis Laxa.)

Table 3. continued from previous page.

			Clinical Findings						
Gene	Gene Disorder		Cutis laxa	Emphysema	Aneurysms	ID/D D	Bladder diverticula	Comment	
RIN2	<i>RIN2</i> -related cutis laxa (MACS syndrome) (OMIM 613075)	AR	+	_	_	±	Unknown	Very characteristic facial gestalt; ⁶ alopecia; mild cutis laxa, mostly manifest as redundant, hyperextensible facial skin (See also Neurometabolic Cutis Laxa.)	
SLC2A10	Arterial tortuosity syndrome	AR	+	-	+	_	_	May display droopy facial appearance similar to other forms of cutis laxa ⁷ & have a high palate w/dental crowding; widespread arterial tortuosity	

ADCL = autosomal dominant cutis laxa; ARCL = autosomal recessive cutis laxa; CDG = congenital disorder of glycosylation; DD = developmental delay; ID = intellectual disability; MACS = *m*acrocephaly, *a*lopecia, *c*utis laxa, & *s*coliosis; MOI = mode of inheritance; SVAS = supravalvular aortic stenosis

1. Beyens et al [2019]

- 2. Verlee et al [2021]
- 3. McKenzie et al [2021]
- 4. Pottie et al [2021]
- 5. Sousa et al [2014], Piard et al [2018]

6. Basel-Vanagaite et al [2009]

7. Callewaert et al [2008], Beyens et al [2019]

Neurometabolic Cutis Laxa

The term "neurometabolic cutis laxa" has been suggested for a group of diseases related to inborn errors of metabolism. These disorders combine cutis laxa and skeletal defects with neurometabolic findings and result from pathogenic variants causing aberrant intracellular processing of extracellular matrix proteins as well as other proteins necessary for neurometabolic homeostasis.

Known genetic defects involved in neurometabolic cutis laxa include:

- Aberrant glycosylation due to reduced acidification of the secretory vesicles (caused by defects in subunits of the v-ATPase transporter, including *ATP6V0A2*, *ATP6V1E1*, *ATP6V1A*, and *ATP6AP1* [OMIM 300972]);
- Defects in transporters for cofactors necessary for enzymes in the glycosylation pathway (*ATP7A*, encoding a copper transporter);
- Defects in proteins involved in retrograde Golgi-to-ER transport (*COG7* [see Congenital Disorders of N-Linked Glycosylation and Multiple Pathway Overview], *GORAB*, *NBAS*, *RIN2*);
- Defects in enzymes involved in mitochondrial processes that include proline synthesis (*PYCR1*, encoding pyrroline-5-carboxylate reductase 1, and *ALDH18A1*, encoding delta-1-pyrroline-5-carboxylate synthase);
- Defects in enzymes involved in the synthesis of reducing equivalents to protect the cell from reactive oxygen species (*TALDO1* [OMIM 606003]);
- Defects in phosphatidylserine synthesis (PTDSS1) and mitochondrial fatty acid beta-oxidation (ECHS1).

Note: For simplicity and clarity, not all of the growing list of genes involved in neurometabolic cutis laxa have been included in Table 3.

Management

No clinical practice guidelines for ELN-related cutis laxa have been published.

Evaluations Following Initial Diagnosis

To establish the extent of disease and needs in an individual diagnosed with *ELN*-related cutis laxa, the evaluations summarized in Table 4 (if not performed as part of the evaluation that led to the diagnosis) are recommended.

System/Concern	Evaluation	Comment
Cardiovascular	Echocardiography	To evaluate:Aortic valve morphologyDiameter of aortic root & ascending aorta
	MR angiography	 To evaluate arterial tortuosity To enable visualization of ascending aorta when echocardiography is inadequate Baseline testing at age 15 yrs
	Chest radiography	Baseline eval before puberty
Pulmonary	High-resolution computed tomography	To evaluate severity of emphysema in symptomatic persons
r unnonar y	Peak flow measurement	Baseline testing usually at age 5 yrs
	Pulmonary function tests	Baseline testing at age 7 yrs
Urogenital system	Ultrasound exam	To evaluate for bladder diverticula
Ophthalmologic	Routine eye exam by ophthalmologist	W/attn to whether ptosis is obscuring pupil & causing person to adopt head tilt to clear pupillary axis
Joint laxity/pain	Physical therapy	To identify joint hyperlaxity & joint instability/subluxationsTo evaluate general posture
Self-esteem	Psychological screening	Assess for need for intervention for significant self-esteem issues requiring proactive psychological support.
Genetic counseling	By genetics professionals ¹	To inform affected persons & their families re nature, MOI, & implications of <i>ELN</i> -related cutis laxa to facilitate medical & personal decision making
Family support & resources	 Assess need for: Community or online resources such as Parent to Parent; Social work involvement for parental support. 	

Table 4. Recommended Evaluations Following	Initial Diagnosis in Individuals with <i>ELN</i> -Related Cutis Laxa
Tuble 1. Recommended Evaluations I onowing	minute Diagnosis in marriadais with EET Related Outis Ean

MOI = mode of inheritance

1. Medical geneticist, certified genetic counselor, certified advanced genetic nurse

Treatment of Manifestations

There is no cure for ELN-related cutis laxa.

Supportive treatment. Experience in treating individuals with *ELN*-related cutis laxa is very limited. Treatment is largely symptomatic and serves to improve quality of life, maximize function, and reduce complications. It ideally involves multidisciplinary care by specialists in relevant fields (Table 5).

••		
Manifestation/ Concern	Treatment	Considerations/Other
Inguinal hernia	Repair w/mesh.	↑ risk for recurrence
Aortic root dilatation	Aortic root repair (Bentall or David procedure depending on aortic valve function)	 Best thresholds for aortic repair are not established. In general, criteria for Marfan syndrome can be used. Effectiveness of beta-blocking agents or angiotensin receptor antagonists in slowing aortic root dilatation has not been evaluated, but (as w/other connective tissue disorders) these are likely beneficial. For beta-blocking agents, caution is appropriate in persons w/ (reversible) obstructive airway disease, & cardio-selective beta-blocking agents may be preferred.
Emphysema	Beta mimetics, anticholinergic agents	Avoid use of anticholinergic agents in persons w/bladder diverticula.
Bladder diverticula	 Education on complete bladder emptying when voiding Antibiotic prophylaxis in case of incomplete voiding & recurrent urinary tract infections PT to strengthen pelvic floor to help prevent prolapse of pelvic organs Catheterization if significant urinary residual after voiding 	
Joint hypermobility	РТ	Encourage non-weight-bearing exercise such as cycling & swimming.
Joint pain	PTPain medications in case of acute aggravation of pain	Lifestyle recommendationsNon-weight-bearing exercise such as cycling & swimming
Ptosis	Eyelid surgery	Surgery is recommended when eyelid obscures pupil &/or sagging results in recurrent conjunctival infection/irritation.
Skin	Cosmetic surgery, lipofilling	Skin laxity often recurs.Cosmetic interventions are currently not encouraged.
Self-esteem	Psychological support	Such as giving children age-appropriate language to describe their condition to help w/curious peers

Table 5. Supportive Treatment of Manifestations in Individuals with ELN-Related Cutis Laxa

PT = physical therapy

Surveillance

Table 6. Recommended Surveillance for Individuals with ELN-Related Cutis Laxa

System/Concern	Evaluation	Frequency
Cardiovascular	Echocardiography	Annually (or depending on measurements/ progression)
Caruiovasculai	Magnetic resonance angiography	Post puberty, frequency based on observations or every 5 yrs $^{\rm 1}$

Table 6. continued from previous page.

System/Concern	Evaluation	Frequency		
Pulmonary	Lung function tests	 Baseline testing at age 7 yrs Repeat if there is shortness of breath or decline in peak flow measurement. 		
	Peak flow measurement	Baseline testing at age 5 yrsRepeat every 6 mos.		
Inguinal hernia	Clinical eval (Valsalva maneuver)			
Joint pain	Clinical eval	Annually		
Ptosis	Chinical eval			
Bladder diverticula	Ultrasound of urinary tractVoiding cystography	Whenever there is incomplete voiding or urinary tract infections		
Family/Community	Assess family need for social work support (e.g., other local resources) & follow-up genetic counseling if new questions arise (e.g., family planning).	At each visit		

1. Although the risk for arterial aneurysms beyond the ascending aorta is likely low, given the small number of individuals reported with *ELN*-related cutis laxa and the known risks for arterial aneurysm in other connective tissue disorders, it is recommended that the potential risks and benefits of screening with MR angiography be discussed with the patient.

Agents/Circumstances to Avoid

Avoid the following:

- Positive pressure ventilation unless needed to treat life-threatening conditions. No data exist on the potential risk of continuous positive airway pressure (CPAP) for the treatment of sleep apnea. Close follow up is warranted when CPAP is started.
- Contracting respiratory infections
- Tobacco smoking, which can result in rapid, severe loss of lung function in persons with *ELN*-related cutis laxa
- Isometric exercise (which causes an increase in blood pressure)
- Contact sports. The increased risk for joint injury or pain related to contact sports should be discussed. In case of arterial aneurysms reaching diameters necessitating surgery, blunt trauma should be prevented as much as possible (similar to Marfan syndrome guidelines).
- Sunbathing or tanning, to preserve residual skin elasticity. Vitamin D supplementation should be considered in this context, and monitored annually.

Evaluation of Relatives at Risk

See Genetic Counseling for issues related to testing of at-risk relatives for genetic counseling purposes.

Pregnancy Management

At least 21 pregnancies have been reported in affected females. No perinatal complications for the affected mother or the neonate were reported [Zhang et al 1999, Rodriguez-Revenga et al 2004, Urban et al 2005, Szabo et al 2006, Hadj-Rabia et al 2013, Vodo et al 2015, Okuneva et al 2019, Xiao et al 2019, Velandia-Piedrahita et al 2020].

Per guidelines used for women with Marfan syndrome who are planning a pregnancy, women with *ELN*-related cutis laxa require preconception cardiovascular evaluation, including assessment of the aortic root diameter, as well as increased surveillance throughout the pregnancy and six months post partum.

Additionally, pulmonary evaluation and follow up are warranted before and during pregnancy. Pregnancy may aggravate respiratory symptoms as a result of reduced lung volume, resulting in increased respiratory effort in the third trimester.

Uterine prolapse may occur [Urban et al 2005].

Affected women who anticipate pregnancy or become pregnant and are taking a beta-blocker should continue it during pregnancy; however, some other classes of medications, such as angiotensin receptor-blocking agents, are teratogenic and should be discontinued or changed to beta-blocking agents, given the increased risk for teratogenicity (i.e., increased risk for fetal loss, oligohydramnios, and abnormal fetal development) typically related to second- and third-trimester exposure. Women who are planning a pregnancy or who become pregnant while taking an angiotensin receptor blocker can be transitioned to a beta-blocker.

See MotherToBaby for further information on medication use during pregnancy.

Therapies Under Investigation

Search ClinicalTrials.gov in the US and EU Clinical Trials Register in Europe for access to information on clinical studies for a wide range of diseases and conditions. Note: There may not be clinical trials for this disorder.

Genetic Counseling

Genetic counseling is the process of providing individuals and families with information on the nature, mode(s) of inheritance, and implications of genetic disorders to help them make informed medical and personal decisions. The following section deals with genetic risk assessment and the use of family history and genetic testing to clarify genetic status for family members; it is not meant to address all personal, cultural, or ethical issues that may arise or to substitute for consultation with a genetics professional. —ED.

Mode of Inheritance

ELN-related cutis laxa is inherited in an autosomal dominant manner.

Risk to Family Members

Parents of a proband

- About one third of individuals diagnosed with *ELN*-related cutis laxa have an affected parent.
- About two thirds of individuals diagnosed with *ELN*-related cutis laxa have the disorder as the result of a *de novo ELN* pathogenic variant.
- If the proband appears to be the only affected family member (i.e., a simplex case), molecular genetic testing is recommended for the parents of the proband to confirm their genetic status and to allow reliable recurrence risk counseling.
- If the pathogenic variant identified in the proband is not identified in either parent and parental identity testing has confirmed biological maternity and paternity, the following possibilities should be considered:
 - The proband has a *de novo* pathogenic variant.
 - The proband inherited a pathogenic variant from a parent with germline (or somatic and germline) mosaicism. Thus far, germline mosaicism has not been reported in *ELN*-related cutis laxa. Note: Testing of parental leukocyte DNA may not detect all instances of somatic mosaicism and will not detect a pathogenic variant that is present in the germ cells only.
- The family history of some individuals diagnosed with *ELN*-related cutis laxa may appear to be negative because of a milder personal appreciation of a phenotypic presentation in the affected parent. Therefore,

an apparently negative family history cannot be confirmed unless molecular genetic testing has demonstrated that neither parent is heterozygous for the pathogenic variant identified in the proband.

Sibs of a proband. The risk to the sibs of the proband depends on the clinical/genetic status of the proband's parents:

- If a parent of the proband is affected and/or is known to have the pathogenic variant identified in the proband, the risk to the sibs of inheriting the pathogenic variant is 50%.
- A sib who inherits a pathogenic variant is expected to have manifestations of the disorder; however, intrafamilial clinical variability is observed in *ELN*-related cutis laxa.
- If the *ELN* pathogenic variant identified in the proband cannot be detected in the leukocyte DNA of either parent, the recurrence risk to sibs is estimated to be 1% because of the theoretic possibility of parental germline mosaicism [Rahbari et al 2016].
- If the parents have not been tested for the *ELN* pathogenic variant but are clinically unaffected, the risk to the sibs of a proband appears to be low. However, sibs of a proband with clinically unaffected parents are still presumed to be at increased risk for *ELN*-related cutis laxa because of the possibility of a mild presentation in a heterozygous parent or the theoretic possibility of parental germline mosaicism.

Offspring of a proband. Each child of an individual with *ELN*-related cutis laxa has a 50% chance of inheriting the *ELN* pathogenic variant.

Other family members. The risk to other family members depends on the status of the proband's parents: if a parent has the *ELN* pathogenic variant, the parent's family members may be at risk.

Related Genetic Counseling Issues

Family planning

- The optimal time for determination of genetic risk and discussion of the availability of prenatal/ preimplantation genetic testing is before pregnancy.
- It is appropriate to offer genetic counseling (including discussion of potential risks to offspring and reproductive options) to young adults who are affected or at risk.

Prenatal Testing and Preimplantation Genetic Testing

Once the *ELN* pathogenic variant has been identified in an affected family member, prenatal and preimplantation genetic testing are possible.

Differences in perspective may exist among medical professionals and within families regarding the use of prenatal testing. While most centers would consider use of prenatal testing to be a personal decision, discussion of these issues may be helpful.

Resources

GeneReviews staff has selected the following disease-specific and/or umbrella support organizations and/or registries for the benefit of individuals with this disorder and their families. GeneReviews is not responsible for the information provided by other organizations. For information on selection criteria, click here.

• DermNet NZ

New Zealand

Cutis Laxa

• MedlinePlus

Cutis laxa

Genodermatoses Network - Fondation René Touraine

The network on rare genetic skin diseases for professionals and patients. France Our Network

Molecular Genetics

Information in the Molecular Genetics and OMIM tables may differ from that elsewhere in the GeneReview: tables may contain more recent information. —ED.

Table A. ELN-Related Cutis Laxa: Genes and Databases

Gene	Chromosome Locus	Protein	Locus-Specific Databases	HGMD	ClinVar
ELN	7q11.23	Elastin	ELN database	ELN	ELN

Data are compiled from the following standard references: gene from HGNC; chromosome locus from OMIM; protein from UniProt. For a description of databases (Locus Specific, HGMD, ClinVar) to which links are provided, click here.

Table B. OMIM Entries for ELN-Related Cutis Laxa (View All in OMIM)

123700	CUTIS LAXA, AUTOSOMAL DOMINANT 1; ADCL1
130160	ELASTIN; ELN

Molecular Pathogenesis

ELN pathogenic variants causing *ELN*-related cutis laxa result in a shift in the reading frame in the last four exons of the *ELN* transcript, causing an elongated sequence at the C terminus of the protein tropoelastin. The altered tropoelastin is stable and secreted [Szabo et al 2006, Callewaert et al 2011]. When in the secretory pathway, the abnormal protein interacts with wild type tropoelastin increasing self-aggregation (coacervation) and clump formation that impedes proper crosslinking in elastic fibers by lysyl oxidases [Callewaert et al 2011]. As a result, electron microscopy of skin biopsies shows abnormal elastic fibers that appear as amorphic clumps without parallel directionality to the microfibrils [Callewaert et al 2011].

Mechanism of disease causation. *ELN* pathogenic variants that cause *ELN*-related cutis laxa result in an abnormal protein with an extended C terminal. The pathogenic variant may result in a frameshift with a readthrough in the 3' untranslated region or result in inclusion of noncoding sequences in the mature mRNA. Mutated tropoelastin has been shown to aggregate with wild type elastin. Hence, the likely mechanism is a dominant-negative effect [Callewaert et al 2011].

Although other mechanisms of *ELN* variants have been described, confirmation is necessary to establish a causal relationship with typical *ELN*-related cutis laxa [Graul-Neumann et al 2008, Velandia-Piedrahita et al 2020].

ELN-specific laboratory technical considerations. Most identified pathogenic variants in *ELN*-related cutis laxa cause an *ELN* frameshift affecting exons 30-34 and result in an extended open reading frame.

A more complex gene duplication/triplication was reported in one family by Urban et al [2005]. The predicted open reading frame similarly extended beyond the typical stop codon.

Molecular testing should include analysis for deep intronic variants. One reported intronic splice variant (c.2272+20), causing inclusion of a 19-base pair intronic sequence in the mature *ELN* mRNA resulting in a

frameshift, was reported in a boy age five years with a phenotype indistinguishable from other individuals with *ELN*-related cutis laxa [Vodo et al 2015].

Table 7. Notable ELN Pathogenic Variants

Reference Sequences	DNA Nucleotide Change (Alias ¹)	Predicted Protein Change	Comment [Reference]
NM_001278939.2 NP_001265868.1	c.1708C>T ² (1621C>T)	p.Arg570Ter	Typically assoc w/SVAS & reported in 1 family w/ <i>ELN</i> -related cutis laxa [Graul-Neumann et al 2008]
	c.2272+20C>G (2086+20)	p.Val697ArgfsTer57	Deep intronic variant [Vodo et al 2015]

Variants listed in the table have been provided by the authors. *GeneReviews* staff have not independently verified the classification of variants.

GeneReviews follows the standard naming conventions of the Human Genome Variation Society (varnomen.hgvs.org). See Quick Reference for an explanation of nomenclature.

1. Variant designation that does not conform to current naming conventions

2. This nucleotide change affects the nucleotide immediately upstream of the donor splice site of intron 25 and is predicted to affect splicing.

Chapter Notes

Author Notes

Bert Callewaert is an Associate Professor at Ghent University and a pediatrician/clinical geneticist at the Center for Medical Genetics of the Ghent University Hospital. His research focuses on connective tissue disorders (including arterial tortuosity syndrome, cutis laxa syndromes, and familial thoracic aortic aneurysms). Both zebra fish and mouse models are used to gain insight into the pathogenesis of these disorders.

Dr Callewaert is actively involved in clinical research regarding individuals with *ELN*-related cutis laxa. He would be happy to communicate with persons who have any questions regarding diagnosis of *ELN*-related cutis laxa or other considerations.

Contact Dr Callewaert to inquire about the interpretation of ELN variants of uncertain significance.

Dr Callewaert is also interested in hearing from clinicians treating families affected by cutis laxa in whom no causative variant has been identified through molecular genetic testing of the genes known to be involved in this group of disorders.

Email: bert.callewaert@ugent.be

Website: Center for Medical Genetics, Ghent University Hospital

Zsolt Urban is an Associate Professor of Human Genetics at the Graduate School of Public Health of the University of Pittsburgh. His research is focused on cutis laxa and related disorders. His research team pursues clinical, cell culture, and animal model studies to characterize the natural history of cutis laxa and identify the genetic causes and underlying molecular mechanisms responsible for this group of disorders.

For more information, go to the Cutis Laxa Research Study website or email urbanz@pitt.edu.

Acknowledgments

Bert Callewaert is a Senior Clinical Investigator of the Fund for Scientific Research-Flanders. Zsolt Urban is funded by a National Institutes of Health grant HL090648.

Revision History

- 29 September 2022 (bp) Review posted live
- 25 January 2022 (bc) Original submission

References

Literature Cited

- Basel-Vanagaite L, Sarig O, Hershkovitz D, Fuchs-Telem D, Rapaport D, Gat A, Isman G, Shirazi I, Shohat M, Enk CD, Birk E, Kohlhase J, Matysiak-Scholze U, Maya I, Knopf C, Peffekoven A, Hennies HC, Bergman R, Horowitz M, Ishida-Yamamoto A, Sprecher E. RIN2 deficiency results in macrocephaly, alopecia, cutis laxa, and scoliosis: MACS syndrome. Am J Hum Genet. 2009;85:254–63. PubMed PMID: 19631308.
- Beyens A, Boel A, Symoens S, Callewaert B. Cutis laxa: a comprehensive overview of clinical characteristics and pathophysiology. Clinical genetics. 2021a;99:53–66. PubMed PMID: 33058140.
- Beyens A, Pottie L, Sips P, Callewaert B. Clinical and molecular delineation of cutis laxa syndromes: paradigms for homeostasis. Advances in experimental medicine and biology. 2021b;1348:273–309. PubMed PMID: 34807425.
- Beyens A, Van Meensel K, Pottie L, De Rycke R, De Bruyne M, Baeke F, Hoebeke P, Plasschaert F, Loeys B, De Schepper S, Symoens S, Callewaert B. Defining the clinical, molecular and ultrastructural characteristics in occipital horn syndrome: two new cases and review of the literature. Genes. 2019;10:528. PubMed PMID: 31336972.
- Callewaert B, Renard M, Hucthagowder V, Albrecht B, Hausser I, Blair E, Dias C, Albino A, Wachi H, Sato F, Mecham RP, Loeys B, Coucke PJ, De Paepe A, Urban Z. New insights into the pathogenesis of autosomaldominant cutis laxa with report of five ELN mutations. Hum Mutat. 2011;32:445–55. PubMed PMID: 21309044.
- Callewaert BL, Willaert A, Kerstjens-Frederikse WS, De Backer J, Devriendt K, Albrecht B, Ramos-Arroyo MA, Doco-Fenzy M, Hennekam RC, Pyeritz RE, Krogmann ON, Gillessen-kaesbach G, Wakeling EL, Nik-zainal S, Francannet C, Mauran P, Booth C, Barrow M, Dekens R, Loeys BL, Coucke PJ, De Paepe AM. Arterial tortuosity syndrome: clinical and molecular findings in 12 newly identified families. Hum Mutat. 2008;29:150–8. PubMed PMID: 17935213.
- Duz MB, Kirat E, Coucke PJ, Koparir E, Gezdirici A, Paepe A, Callewaert B, Seven M. A novel case of autosomal dominant cutis laxa in a consanguineous family: report and literature review. Clin Dysmorphol. 2017;26:142–7. PubMed PMID: 28383366.
- Graul-Neumann LM, Hausser I, Essayie M, Rauch A, Kraus C. Highly variable cutis laxa resulting from a dominant splicing mutation of the elastin gene. Am J Med Genet A. 2008;146A:977–83. PubMed PMID: 18348261.
- Hadj-Rabia S, Callewaert BL, Bourrat E, Kempers M, Plomp AS, Layet V, Bartholdi D, Renard M, De Backer J, Malfait F, Vanakker OM, Coucke PJ, De Paepe AM, Bodemer C. Twenty patients including 7 probands with autosomal dominant cutis laxa confirm clinical and molecular homogeneity. Orphanet J Rare Dis. 2013;8:36. PubMed PMID: 23442826.
- McKenzie F, Mina K, Callewaert B, Beyens A, Dickinson JE, Jevon G, Papadimitriou J, Diness BR, Steensberg JN, Ek J, Baynam G. Severe congenital cutis laxa: Identification of novel homozygous LOX gene variants in two families. Clin Genet. 2021;100:168–75. PubMed PMID: 33866545.
- Mefford HC, Sharp AJ, Baker C, Itsara A, Jiang Z, Buysse K, Huang S, Maloney VK, Crolla JA, Baralle D, Collins A, Mercer C, Norga K, de Ravel T, Devriendt K, Bongers EM, de Leeuw N, Reardon W, Gimelli S, Bena F, Hennekam RC, Male A, Gaunt L, Clayton-Smith J, Simonic I, Park SM, Mehta SG, Nik-Zainal S, Woods CG,

Firth HV, Parkin G, Fichera M, Reitano S, Lo Giudice M, Li KE, Casuga I, Broomer A, Conrad B, Schwerzmann M, Raber L, Gallati S, Striano P, Coppola A, Tolmie JL, Tobias ES, Lilley C, Armengol L, Spysschaert Y, Verloo P, De Coene A, Goossens L, Mortier G, Speleman F, van Binsbergen E, Nelen MR, Hochstenbach R, Poot M, Gallagher L, Gill M, McClellan J, King MC, Regan R, Skinner C, Stevenson RE, Antonarakis SE, Chen C, Estivill X, Menten B, Gimelli G, Gribble S, Schwartz S, Sutcliffe JS, Walsh T, Knight SJ, Sebat J, Romano C, Schwartz CE, Veltman JA, de Vries BB, Vermeesch JR, Barber JC, Willatt L, Tassabehji M, Eichler EE. Recurrent rearrangements of chromosome 1q21.1 and variable pediatric phenotypes. N Engl J Med. 2008;359:1685–99. PubMed PMID: 18784092.

- Merla G, Brunetti-Pierri N, Piccolo P, Micale L, Loviglio MN. Supravalvular aortic stenosis: elastin arteriopathy. Circ Cardiovasc Genet. 2012;5:692–6. PubMed PMID: 23250899.
- Okuneva EG, Kozina AA, Baryshnikova NV, Krasnenko AY, Tsukanov KY, Klimchuk OI, Surkova EI, Ilinsky VV. A novel elastin gene frameshift mutation in a Russian family with cutis laxa: a case report. BMC dermatology. 2019;19:4. PubMed PMID: 30704477.
- Piard J, Lespinasse J, Vlckova M, Mensah MA, Iurian S, Simandlova M, Malikova M, Bartsch O, Rossi M, Lenoir M, Nugues F, Mundlos S, Kornak U, Stanier P, Sousa SB, Van Maldergem L. Cutis laxa and excessive bone growth due to de novo mutations in PTDSS1. Am J Med Genet A. 2018;176:668–75. PubMed PMID: 29341480.
- Pottie L, Adamo CS, Beyens A, Lutke S, Tapaneeyaphan P, De Clercq A, Salmon PL, De Rycke R, Gezdirici A, Gulec EY, Khan N, Urquhart JE, Newman WG, Metcalfe K, Efthymiou S, Maroofian R, Anwar N, Maqbool S, Rahman F, Altweijri I, Alsaleh M, Abdullah SM, Al-Owain M, Hashem M, Houlden H, Alkuraya FS, Sips P, Sengle G, Callewaert B. Bi-allelic premature truncating variants in LTBP1 cause cutis laxa syndrome. Am J Hum Genet. 2021;108:1095–114. PubMed PMID: 33991472.
- Rahbari R, Wuster A, Lindsay SJ, Hardwick RJ, Alexandrov LB, Turki SA, Dominiczak A, Morris A, Porteous D, Smith B, Stratton MR, Hurles ME, et al. Timing, rates and spectra of human germline mutation. Nat Genet. 2016;48:126–33. PubMed PMID: 26656846.
- Richards S, Aziz N, Bale S, Bick D, Das S, Gastier-Foster J, Grody WW, Hegde M, Lyon E, Spector E, Voelkerding K, Rehm HL, et al. Standards and guidelines for the interpretation of sequence variants: a joint consensus recommendation of the American College of Medical Genetics and Genomics and the Association for Molecular Pathology. Genet Med. 2015;17:405–24. PubMed PMID: 25741868.
- Rodriguez-Revenga L, Iranzo P, Badenas C, Puig S, Carrio A, Mila M. A novel elastin gene mutation resulting in an autosomal dominant form of cutis laxa. Arch Dermatol. 2004;140:1135–9. PubMed PMID: 15381555.
- Sousa SB, Jenkins D, Chanudet E, Tasseva G, Ishida M, Anderson G, Docker J, Ryten M, Sa J, Saraiva JM, Barnicoat A, Scott R, Calder A, Wattanasirichaigoon D, Chrzanowska K, Simandlova M, Van Maldergem L, Stanier P, Beales PL, Vance JE, Moore GE. Gain-of-function mutations in the phosphatidylserine synthase 1 (PTDSS1) gene cause Lenz-Majewski syndrome. Nat Genet. 2014;46:70–6. PubMed PMID: 24241535.
- Stenson PD, Mort M, Ball EV, Chapman M, Evans K, Azevedo L, Hayden M, Heywood S, Millar DS, Phillips AD, Cooper DN. The Human Gene Mutation Database (HGMD[®]): optimizing its use in a clinical diagnostic or research setting. Hum Genet. 2020;139:1197–207. PubMed PMID: 32596782.
- Szabo Z, Crepeau MW, Mitchell AL, Stephan MJ, Puntel RA, Yin Loke K, Kirk RC, Urban Z. Aortic aneurysmal disease and cutis laxa caused by defects in the elastin gene. J Med Genet. 2006;43:255–8. PubMed PMID: 16085695.
- Tassabehji M, Metcalfe K, Hurst J, Ashcroft GS, Kielty C, Wilmot C, Donnai D, Read AP, Jones CJ. An elastin gene mutation producing abnormal tropoelastin and abnormal elastic fibres in a patient with autosomal dominant cutis laxa. Hum Mol Genet. 1998;7:1021–8. PubMed PMID: 9580666.
- Urban Z, Gao J, Pope FM, Davis EC. Autosomal dominant cutis laxa with severe lung disease: synthesis and matrix deposition of mutant tropoelastin. J Invest Dermatol. 2005;124:1193–9. PubMed PMID: 15955094.

- Velandia-Piedrahita CA, Morel A, Fonseca-Mendoza DJ, Huertas-Quinones VM, Castillo D, Bonilla JD, Hernandez-Toro CJ, Miranda-Fernandez MC, Restrepo CM, Cabrera R. A novel splice-site mutation in the ELN gene suggests an alternative mechanism for vascular elastinopathies. Appl Clin Genet. 2020;13:233–40. PubMed PMID: 33364810.
- Verlee M, Beyens A, Gezdirici A, Gulec EY, Pottie L, De Feyter S, Vanhooydonck M, Tapaneeyaphan P, Symoens S, Callewaert B. Loss-of-function variants in EFEMP1 cause a recognizable connective tissue disorder characterized by cutis laxa and multiple herniations. Genes. 2021;13:12. PubMed PMID: 35052355.
- Vodo D, Sarig O, Peled A, Frydman M, Greenberger S, Sprecher E. Autosomal-dominant cutis laxa resulting from an intronic mutation in ELN. Exp Dermatol. 2015;24:885–7. PubMed PMID: 26121527.
- Xiao H, Zhang Z, Lyu X, Li T, Guo Q, Wang H, Zhang Q, Su J, Liao S. Zhonghua Yi Xue Yi Chuan Xue Za Zhi. 2019;36:785–8. [Analysis of ELN gene mutation in a pedigree affected with cutis laxa]. PubMed PMID: 31400128.
- Zhang MC, He L, Giro M, Yong SL, Tiller GE, Davidson JM. Cutis laxa arising from frameshift mutations in exon 30 of the elastin gene (ELN). J Biol Chem. 1999;274:981–6. PubMed PMID: 9873040.

License

GeneReviews® chapters are owned by the University of Washington. Permission is hereby granted to reproduce, distribute, and translate copies of content materials for noncommercial research purposes only, provided that (i) credit for source (http://www.genereviews.org/) and copyright (© 1993-2024 University of Washington) are included with each copy; (ii) a link to the original material is provided whenever the material is published elsewhere on the Web; and (iii) reproducers, distributors, and/or translators comply with the GeneReviews® Copyright Notice and Usage Disclaimer. No further modifications are allowed. For clarity, excerpts of GeneReviews chapters for use in lab reports and clinic notes are a permitted use.

For more information, see the GeneReviews® Copyright Notice and Usage Disclaimer.

For questions regarding permissions or whether a specified use is allowed, contact: admasst@uw.edu.